

# Image-Guided Interventions

## Requirements and Planning

Michael W. Vannier, MD  
University of Iowa

# Outline

- Planning for IGI
- Example: Breast Biopsy
- New Requirements
  - Diagnosis after screening
  - Incidentalomas
- Clinical Trials

# Definition of IGI

- Images required for procedure
  - May be pre-op or intra-op or both
- Target is present
- Images are used for guidance, navigation; orientation
- Operator is involved

# Paradigm



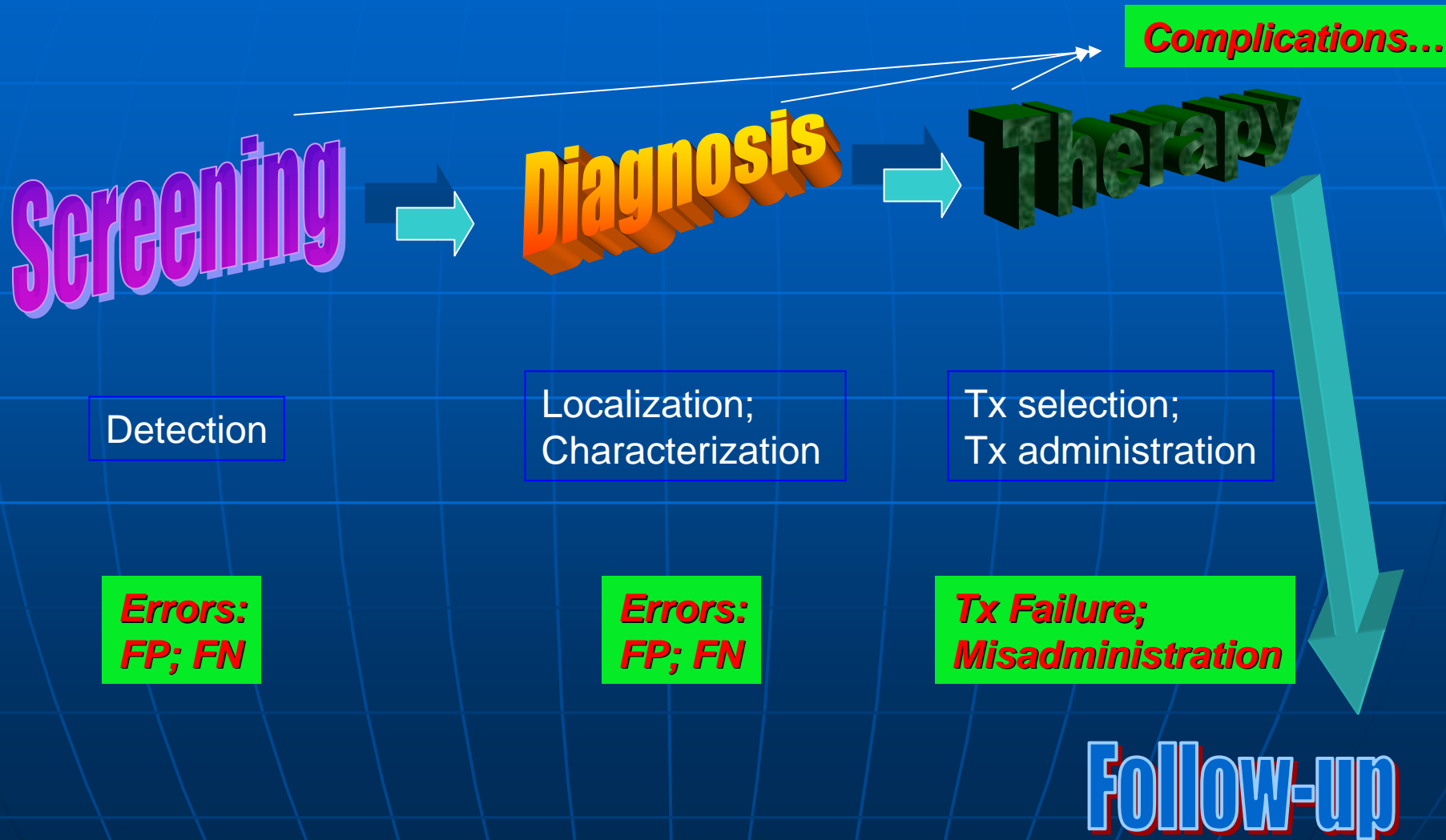

# Technology Adoption S-Curve



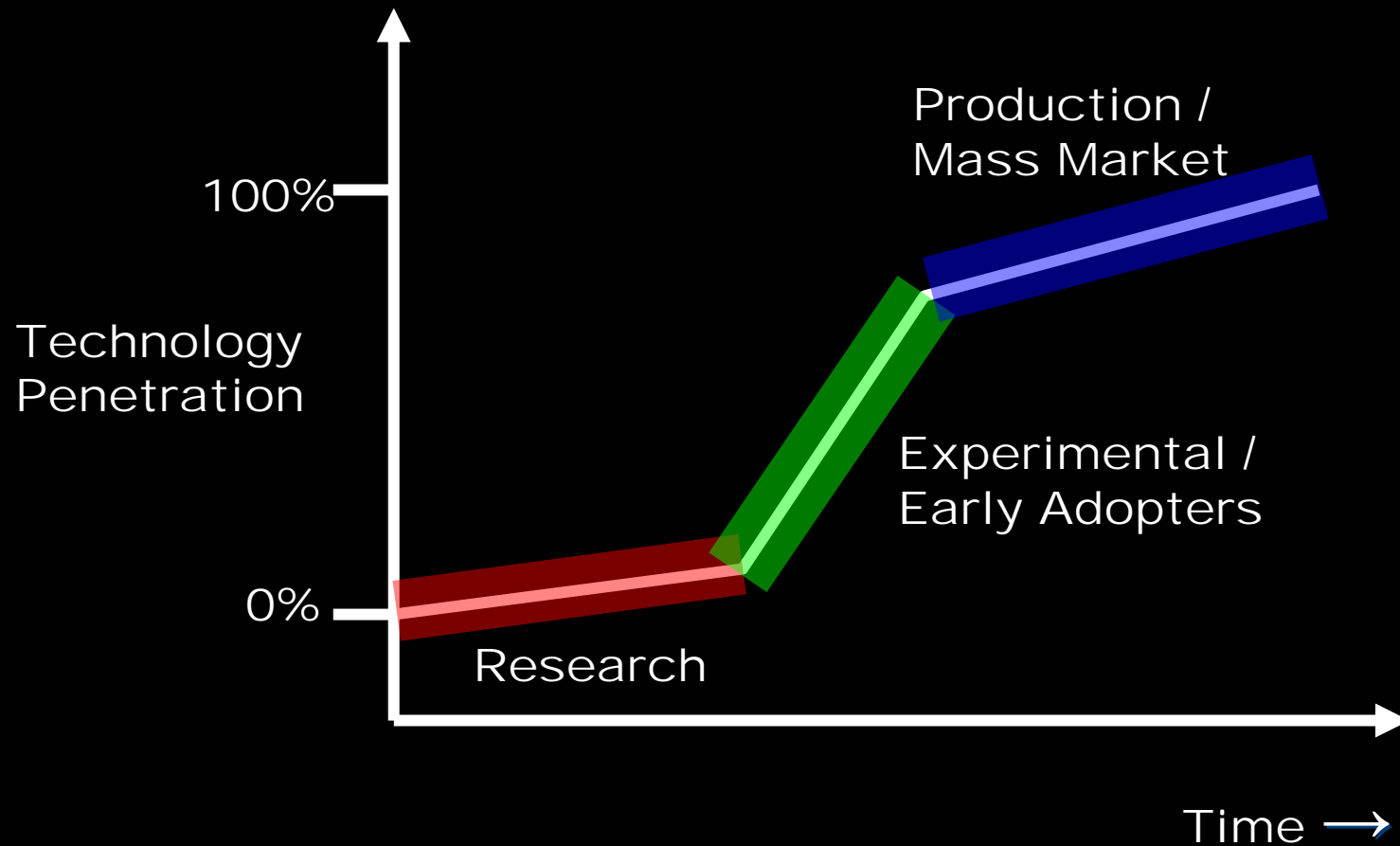

# Minimally Invasive Surgery

- The global market for MIS is currently over \$3 billion, though less than 15% of all surgeries are performed using an MIS approach.
- Advanced procedures, such as Cardiac Surgery, Colon Surgery, Hysterectomy, and Discectomy/Spine Fusion, account annually for over 15 million procedures worldwide, yet have no widely accepted MIS approach.

# Planning Methods

- Breakthrough (Hoshin)
- Quality (House of Quality, Quality Function Deployment)
- Six Sigma
- Technology Roadmapping
- Kano (Unspoken requirements)
- Usability (Poke-Yoke)
- and many others...

# Image Analysis and Visualization

Report of Working Group 4  
Medical Imaging Technology Roadmap  
June 30, 2000

Goal: To provide a market-driven forecast of technologies needed to improve patient care and enhance the global competitiveness of the Canadian medical imaging sector.

<http://strategis.ic.gc.ca/medimage>

**Industry Canada**

**© Medical Imaging Technology Roadmap Steering Committee, 2000**

12 September 2002



# Section 5

## IMAGE ANALYSIS AND VISUALIZATION FOR IMAGE-GUIDED THERAPY

- **Goals**
- **Description**
- **Alternatives**
- **Maturity And Risk**
- **Availability**
- **Breadth of Application**
- **References**
- **Contacts**

# Executive Summary

- Image-guided surgery and therapy offers a less invasive, less costly approach to patient care for a number of procedures.
- However, the requirements for a successful system are demanding.
- Subheadings:
  - accurate systems for instruments tracking in the body;
  - flat-panel stereoscopic display systems;
  - heads-up display systems;
  - automatic patient-image registration;
  - force feedback technologies for visualization;
  - surface matching; and
  - bone-mounted markers.
  - user interface tools
    - Virtual Reality displays,
    - high speed interaction,
    - haptic feedback,
    - robotics,
    - stereoscopic and head-mounted displays.

# Scibermed Virtual Institute

<http://www.scibermed.com/>

Biomedical Research Foundation of Northwest Louisiana



## SVI's Objectives:

**Minimally Invasive Therapy, Imaging, and Energy Delivery  
Technology and Policy Objectives and Roadmaps**

# SVI's Objectives (technology)

1. To develop image-based methods of **tissue identification and characterization** and multimodal image display technologies...
2. To enhance and expand innovative methods of **tissue reconstruction and ablation**...
3. To develop methods to accomplish therapy using the **least invasive** access route feasible....
4. To develop a system for ... **rapidly disseminating** new, effective minimally invasive therapies ...

# IGI – Pro and Con

## ■ Positive

- Less invasive
- May be very fast
- Correlation with function possible
- Better precision
- Fewer complications (NTC)
- Assures “completeness”
- High tech approach
  - (better marketability)

## ■ Negative

- Imaging may be superfluous
  - (e.g., palpable lesion)
- Images may be seductive; lead to overdiagnosis
- Images may be incorrect
  - (need updates)
- Higher cost and complexity
  - Reimbursement uncertainties
- Operator-dependent
  - (variability)
- Requires special equipment and training

# Imaging in Therapy



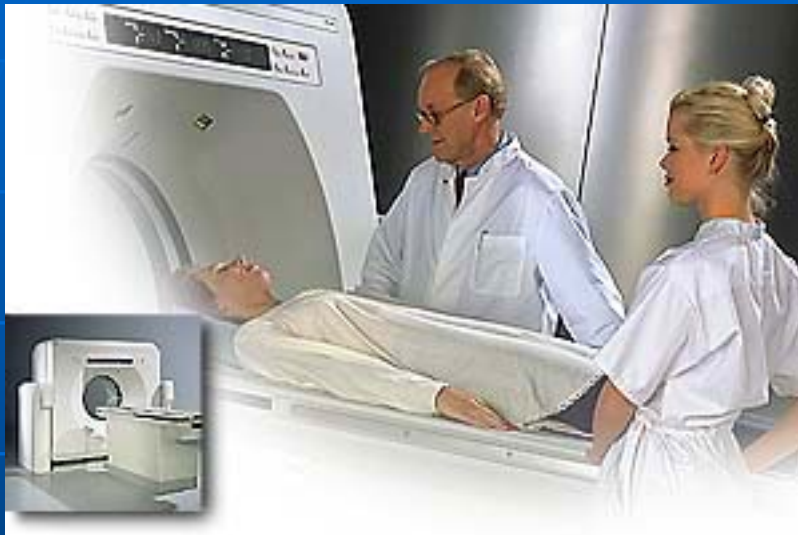

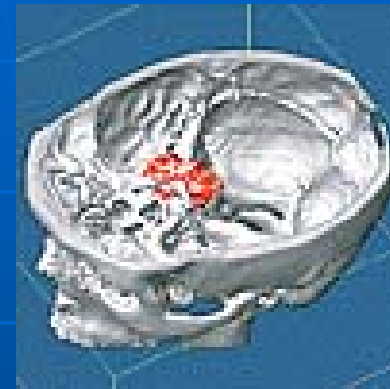

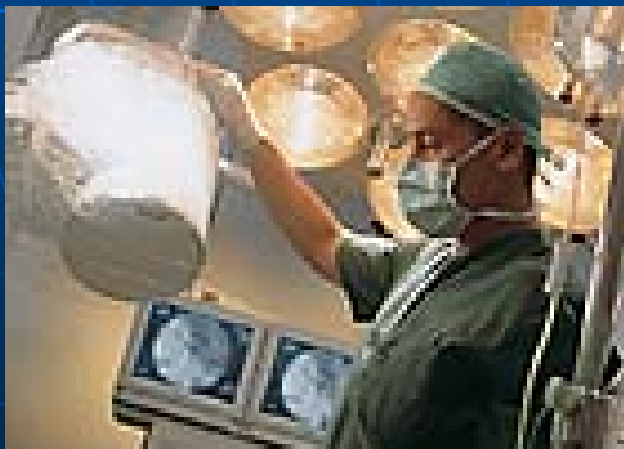

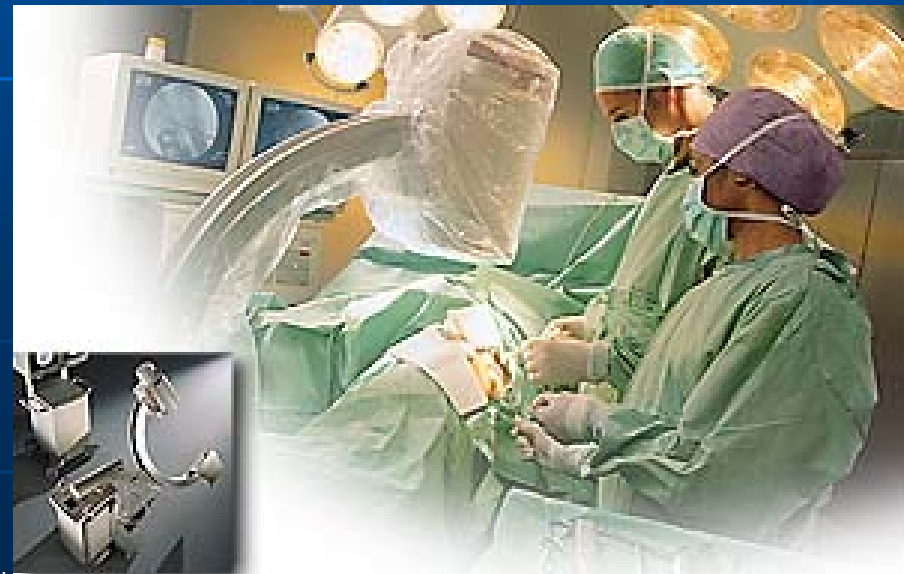

12 September 2002



# Frameless Stereotaxy







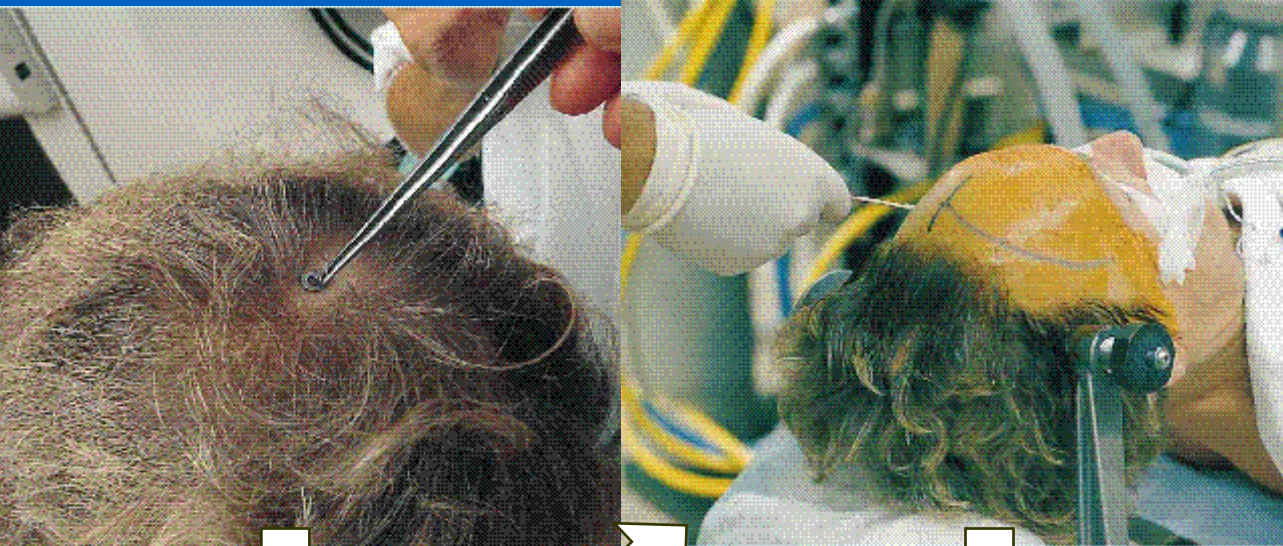

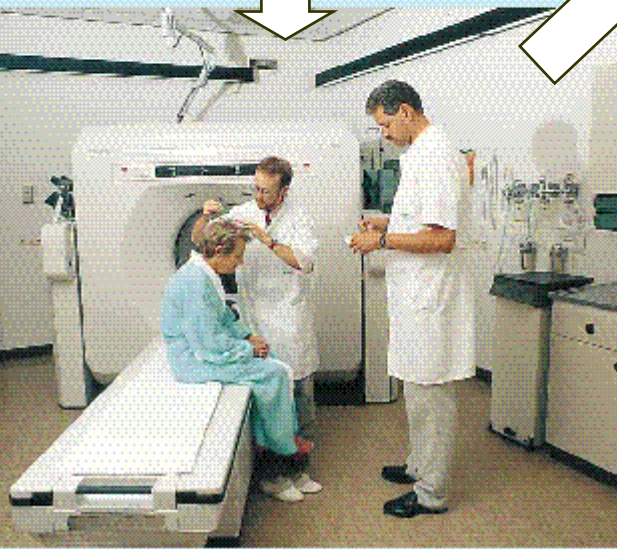

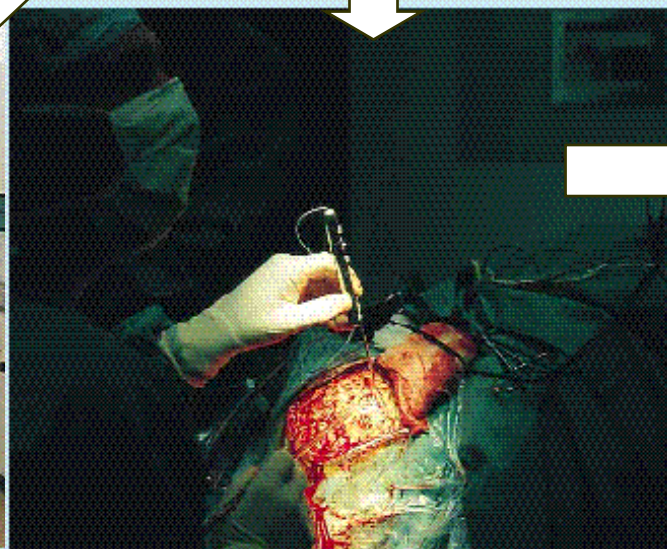

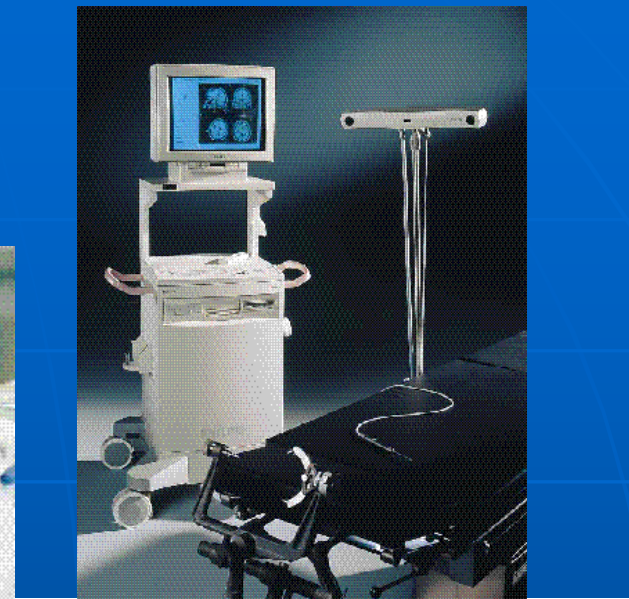

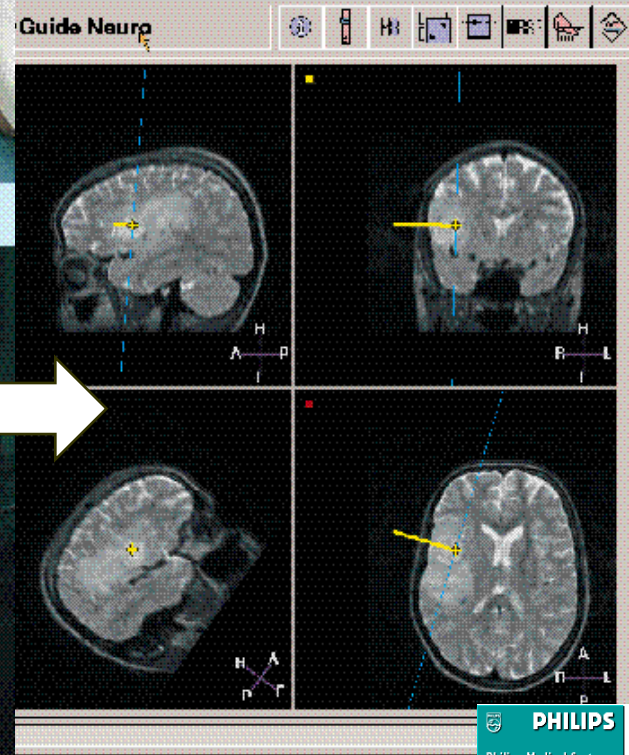

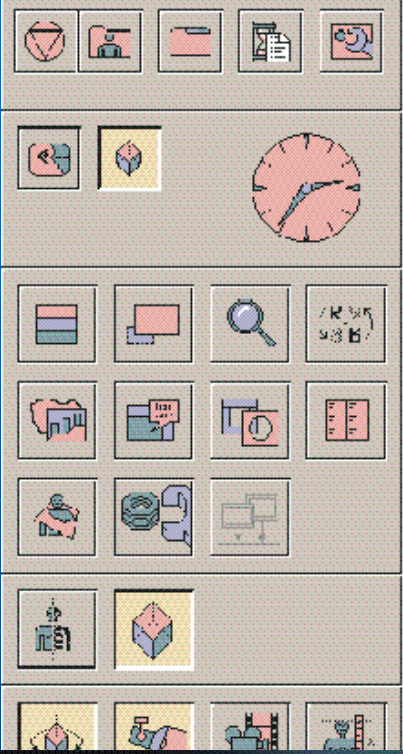

1

0

1

2

0

0



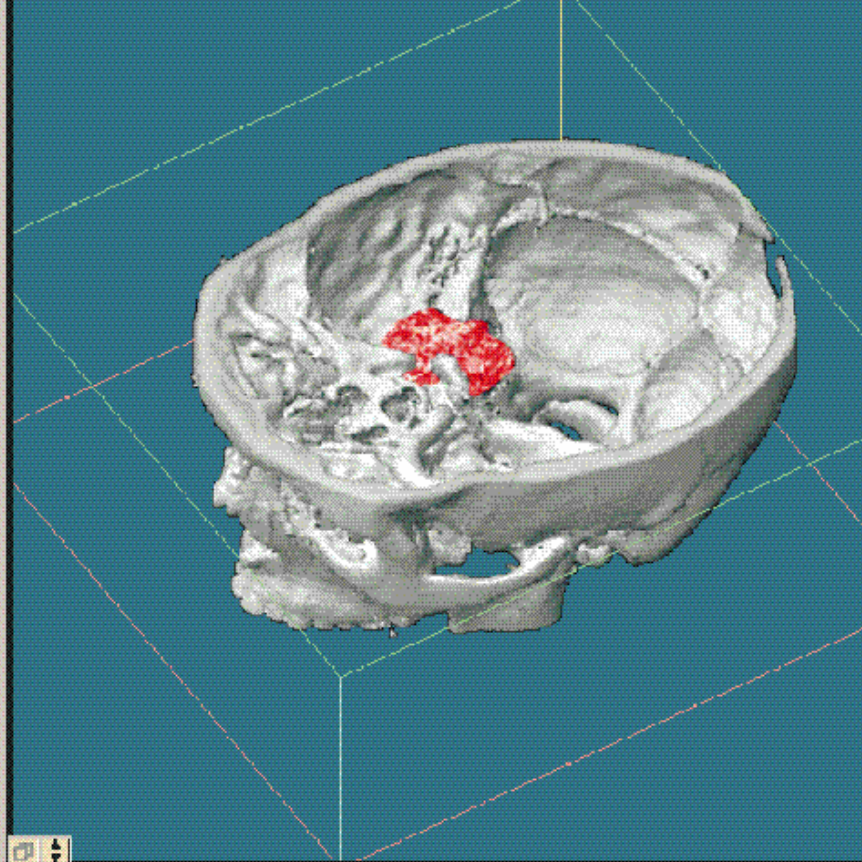

object horizontal rotation

-180 -100 -20 0 180

object elevation

-100 -100 -20 0 180

object roll

-180 -180 -20 0 180

reset object orientation

light source horizontal rotation

-180 -180 -20 0 180

light source elevation

-180 -180 -20 0 180

reset light source



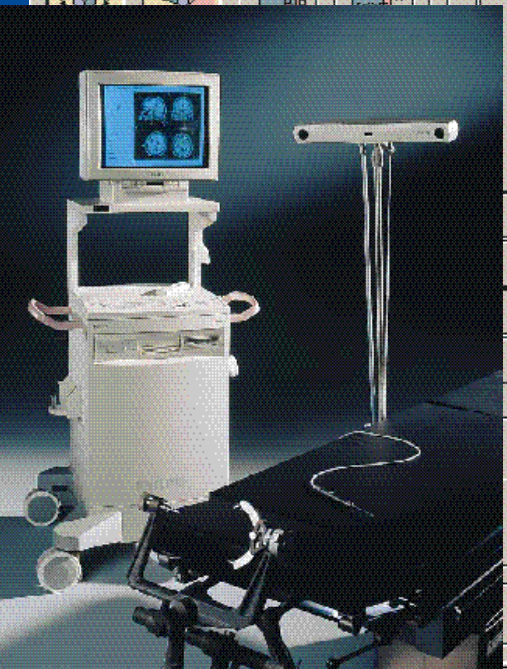

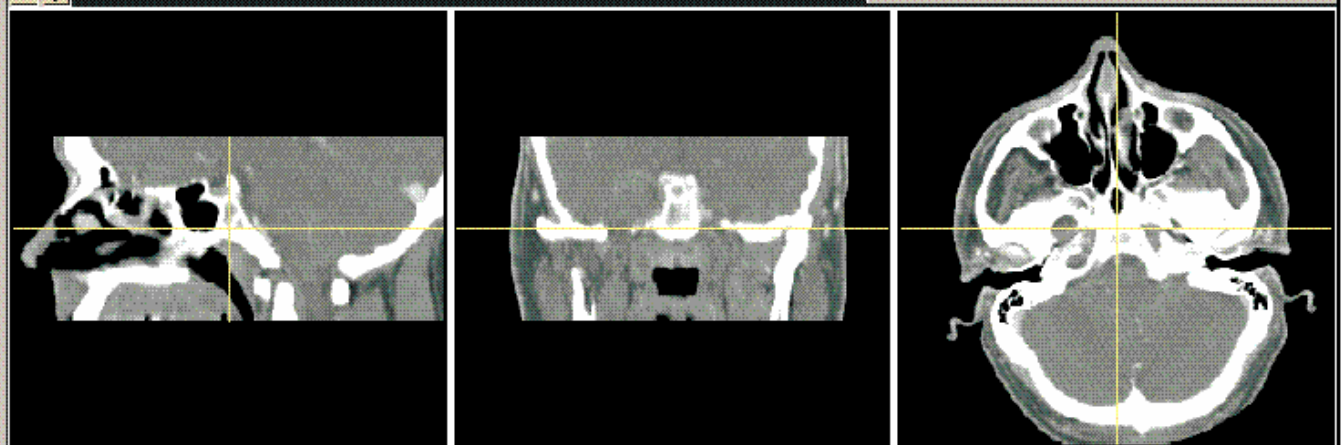

10

25

-10 0 10 20 30 40 50 60 70 80 90 100 110

percents

WWW.WL

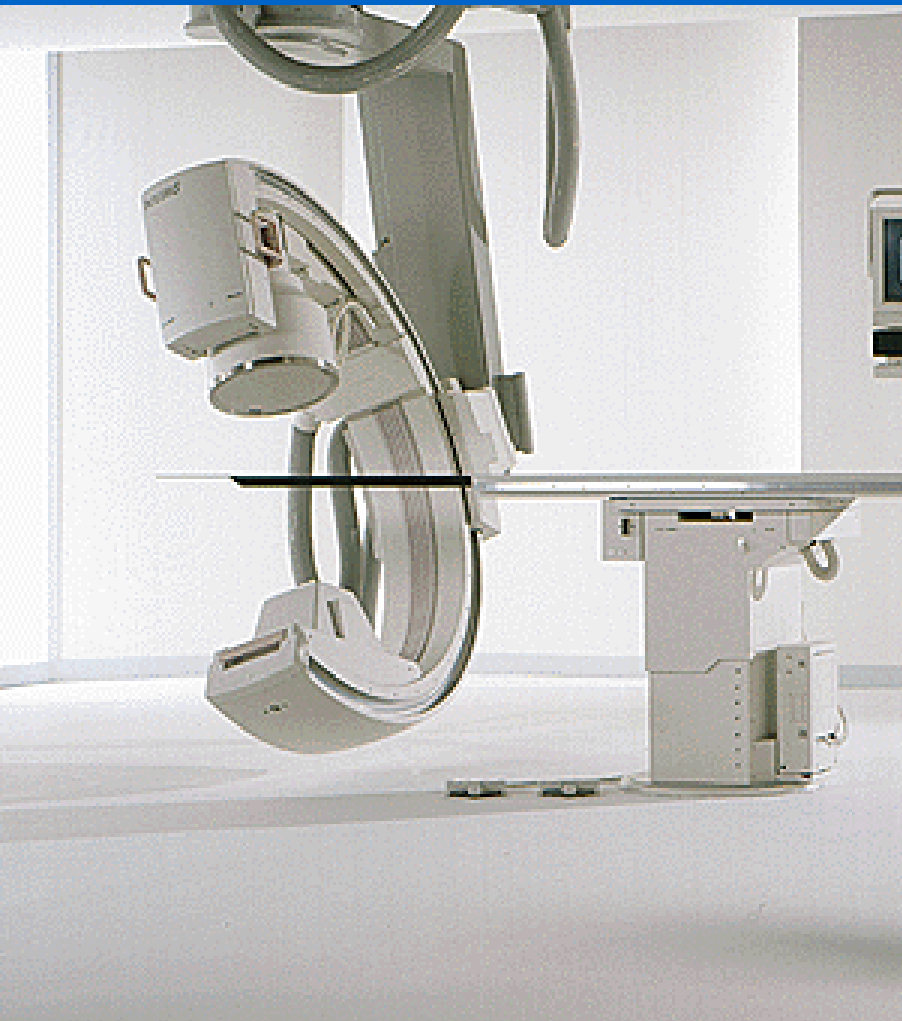

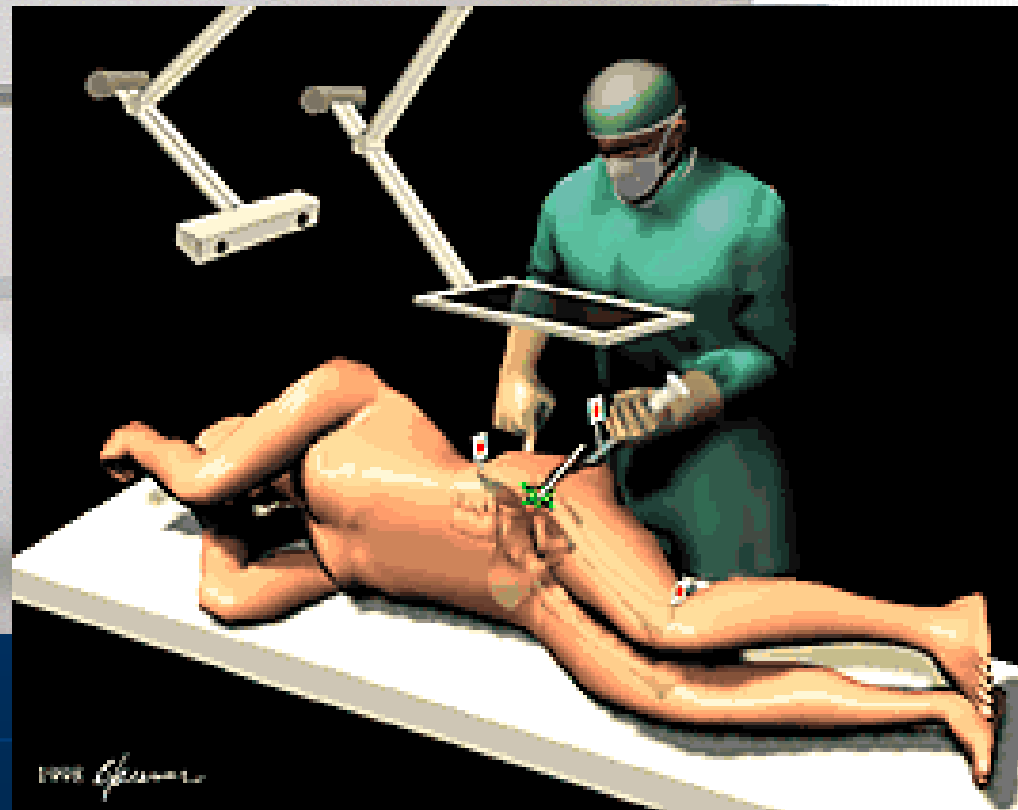

12 September 2002

M. W. Vannier – University of Iowa

# Computer Integrated Surgery



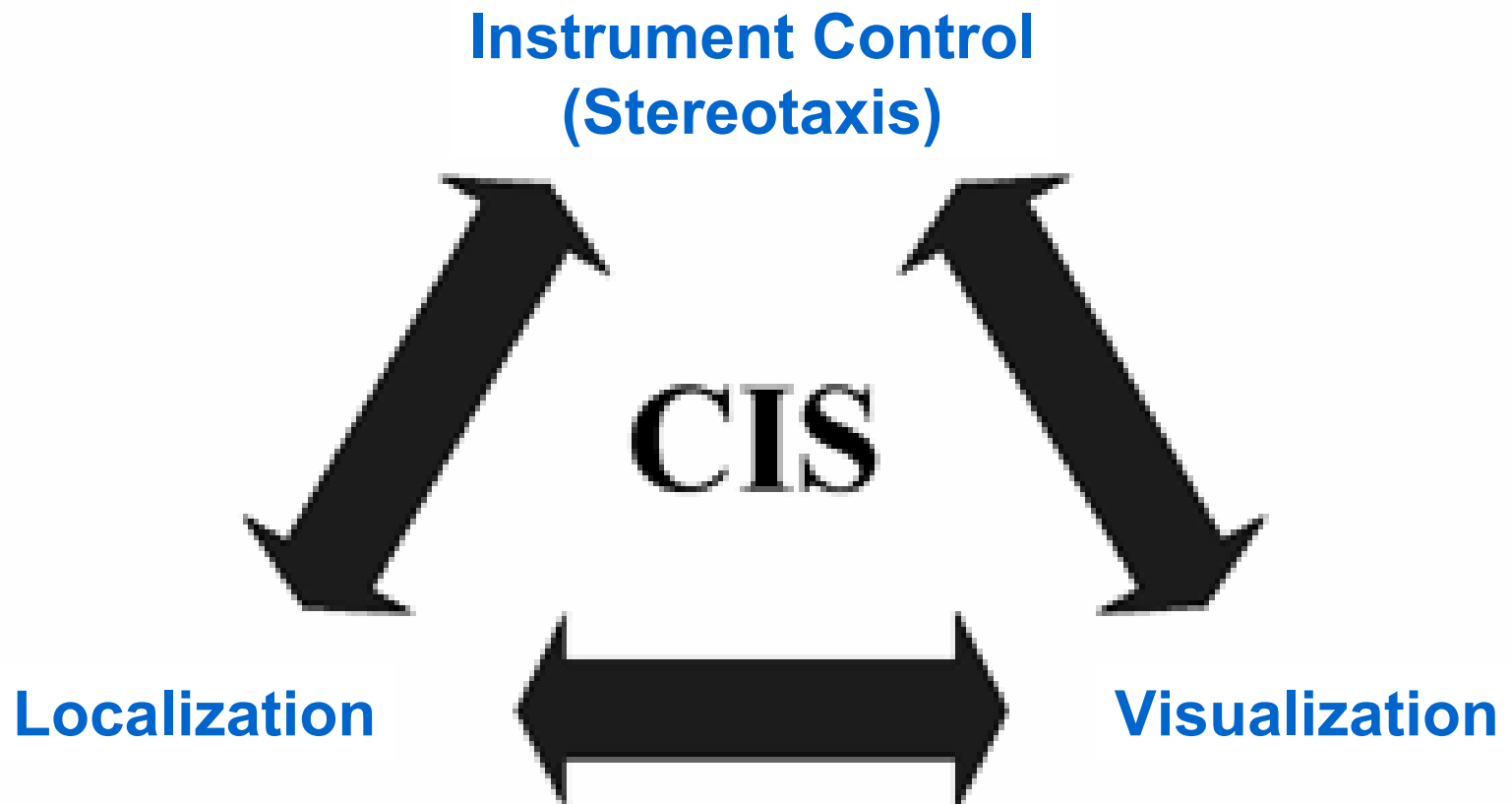

# Image-Guided Minimally Invasive Surgery – Open System Concept







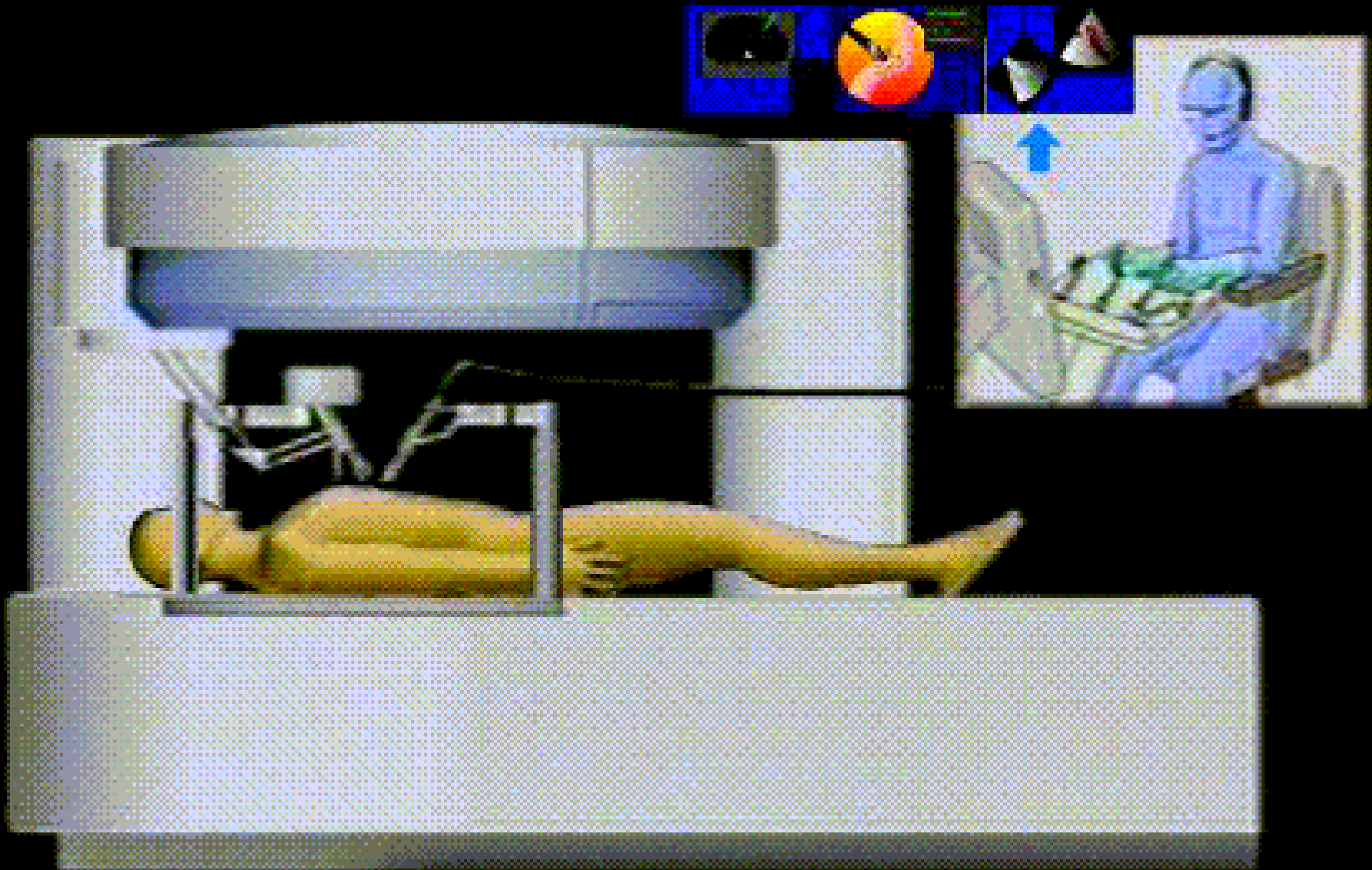

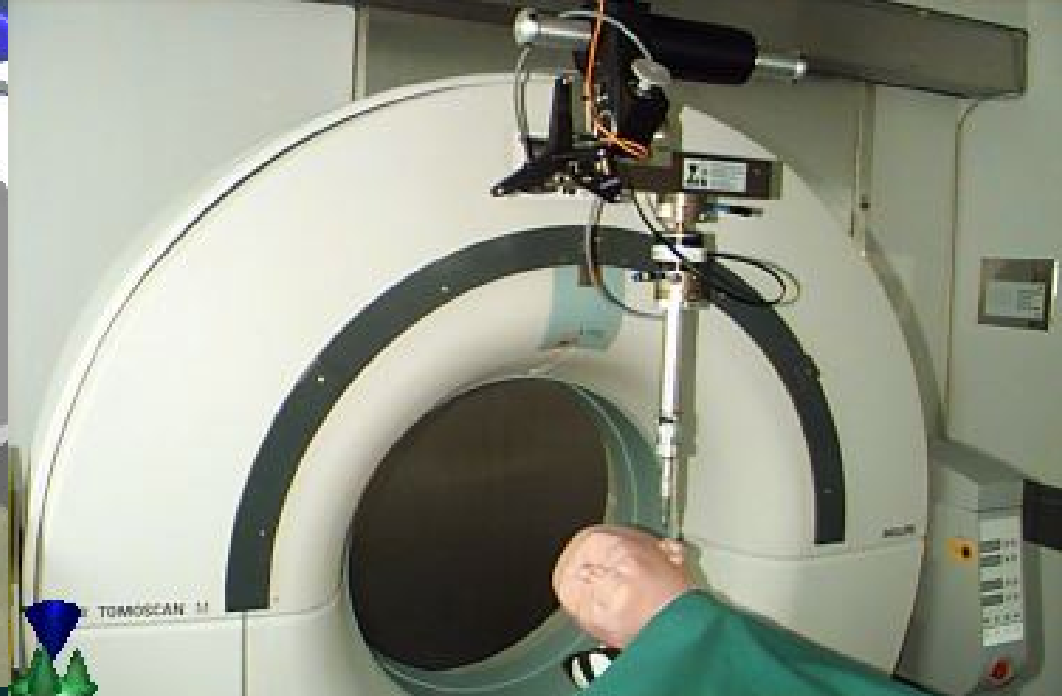

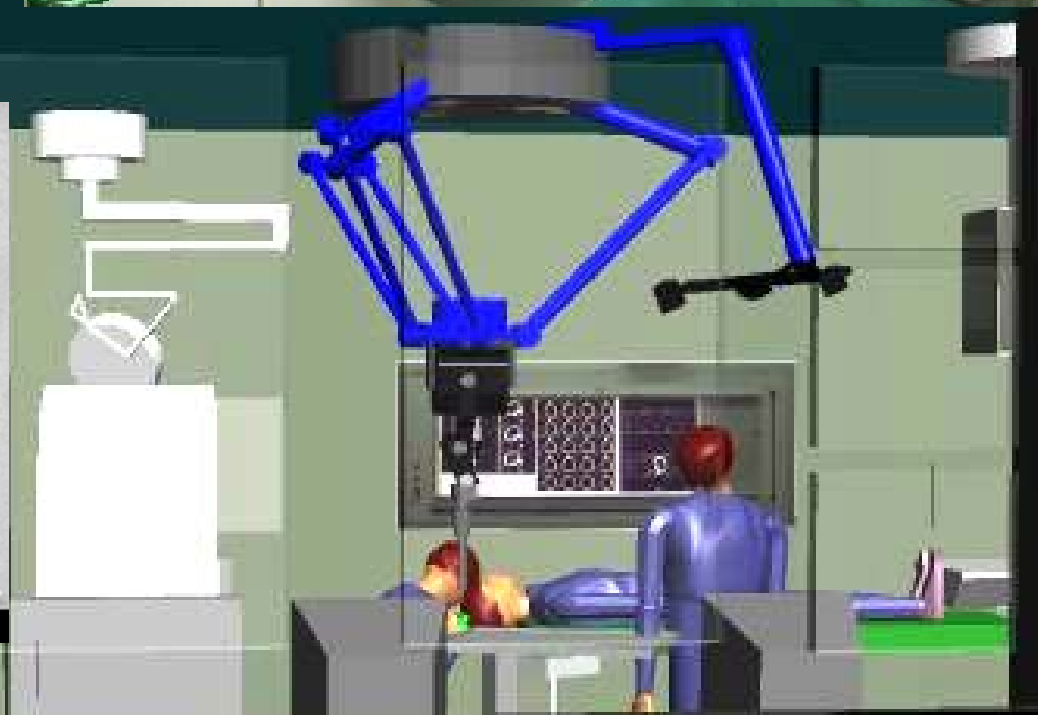

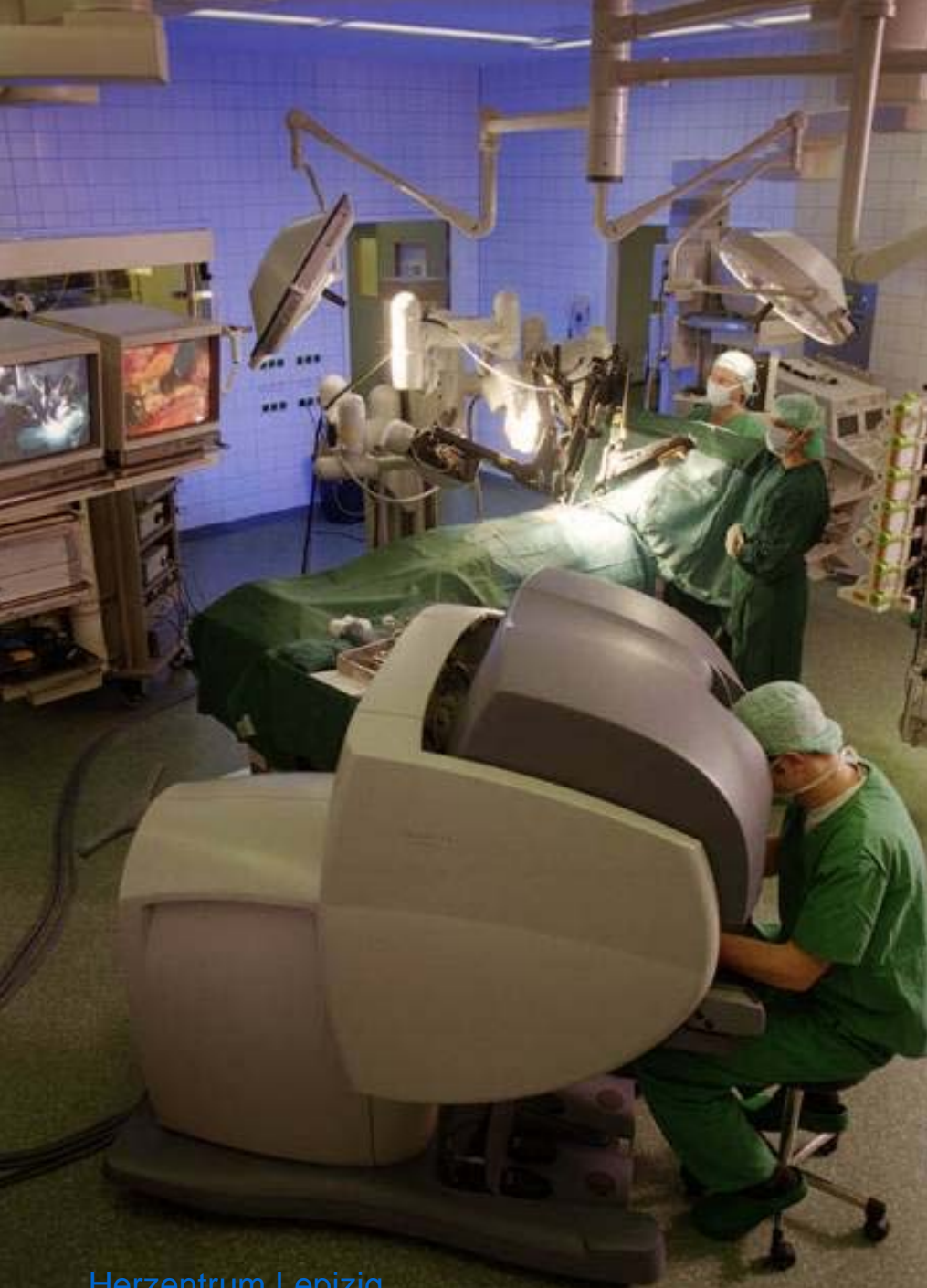

Herzzentrum Leipzig



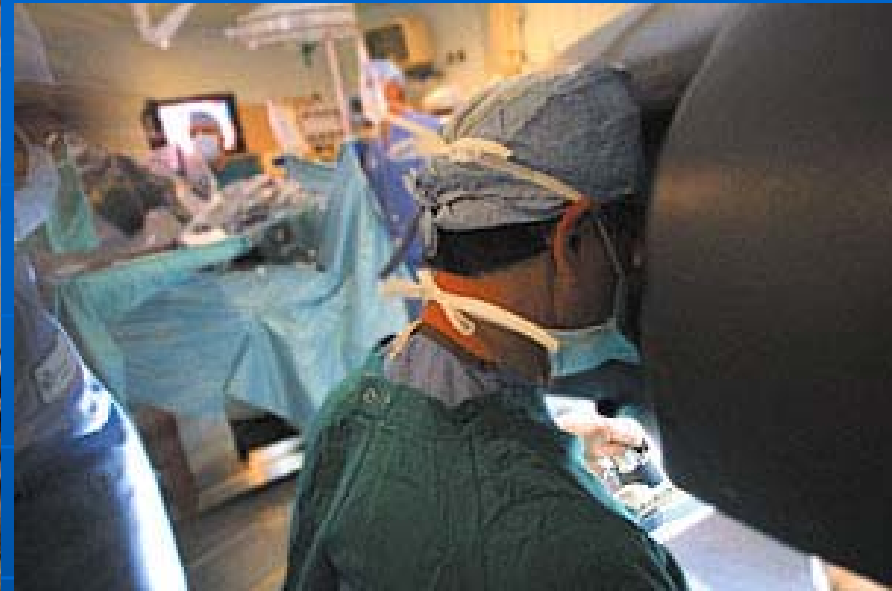

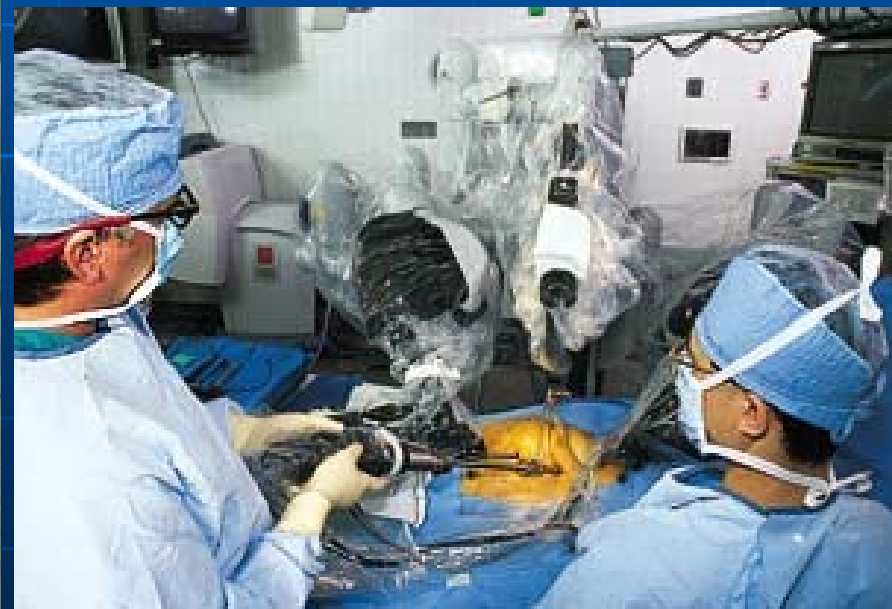

University of Iowa



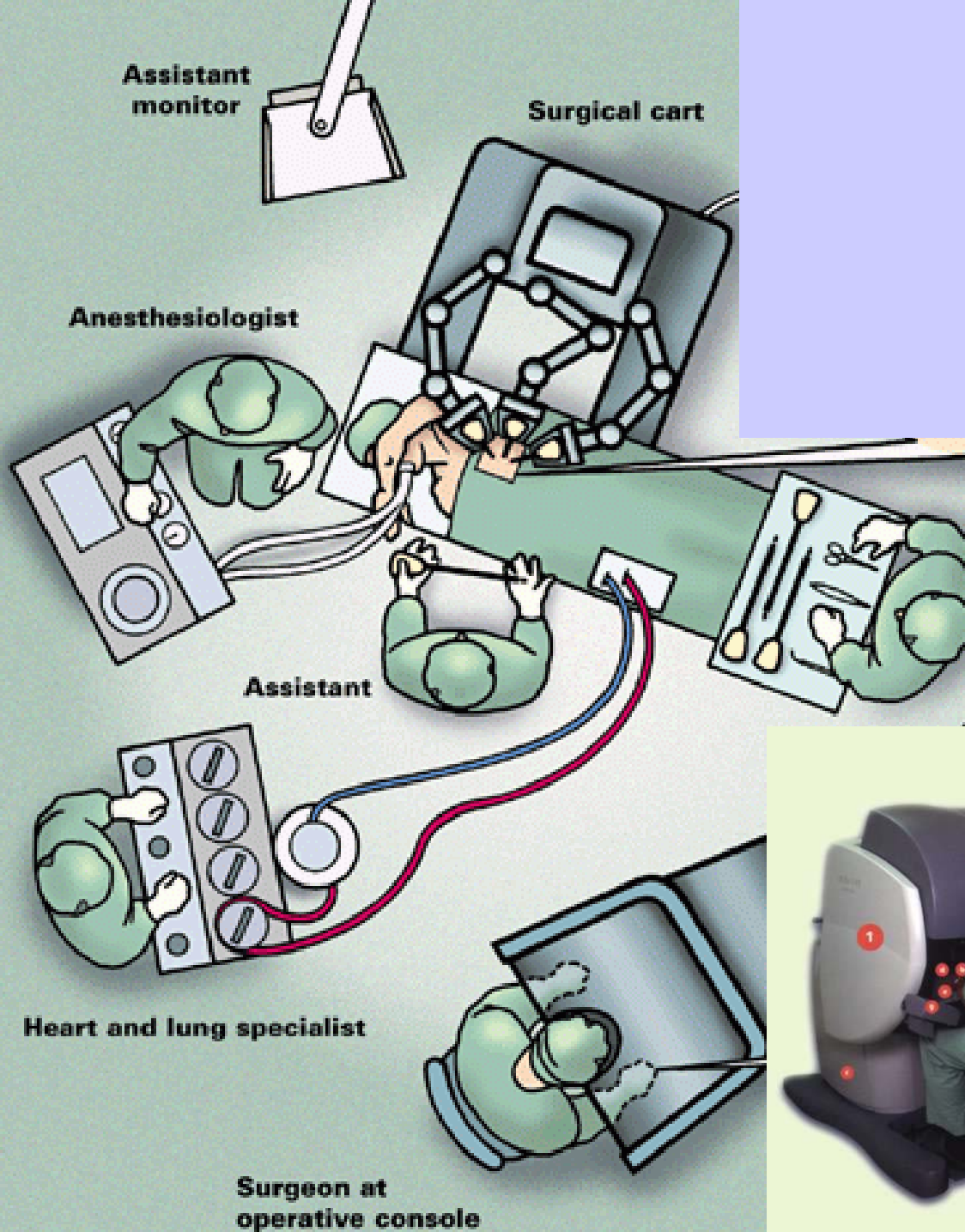

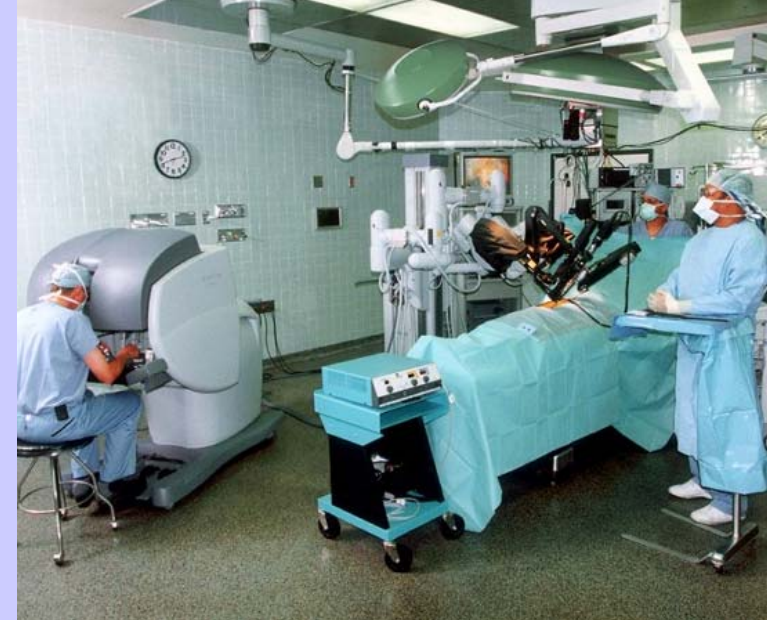

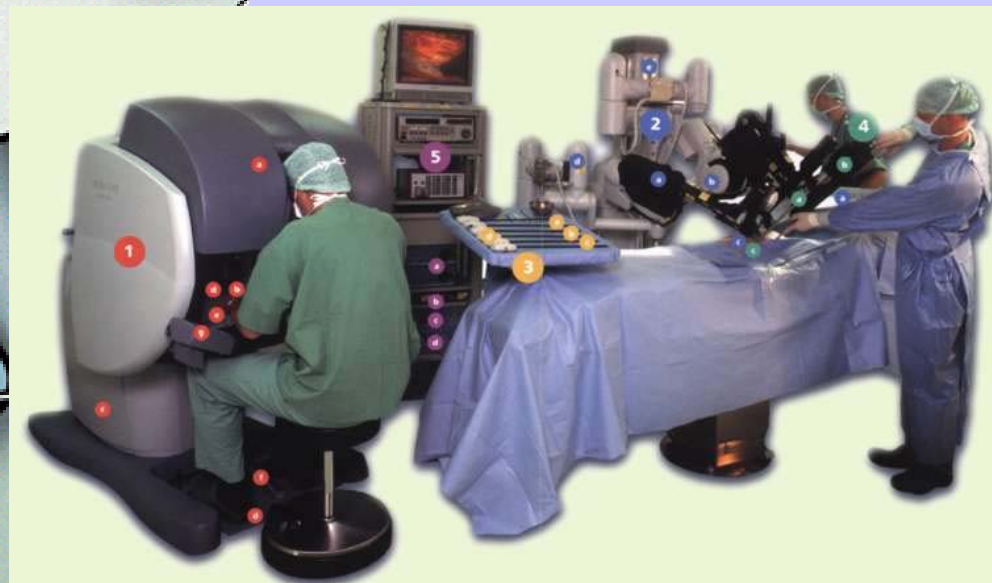

# Image Guided Radiotherapy

- Clinical trials prove benefit for prostate IGRT
- Basic premise is that dose escalation will cure more often with fewer complications
- Problem: variation – in positioning,
  - Both accuracy and precision are important, but reproducibility is essential



# Evidence of IGI Benefit?

- Image-guided radiotherapy of prostate
  - RTOG 3D CRT prostate with dose escalation
- Stereotactic breast biopsy
- Stents, especially coronary
- Others,...

# Screening Paradigm



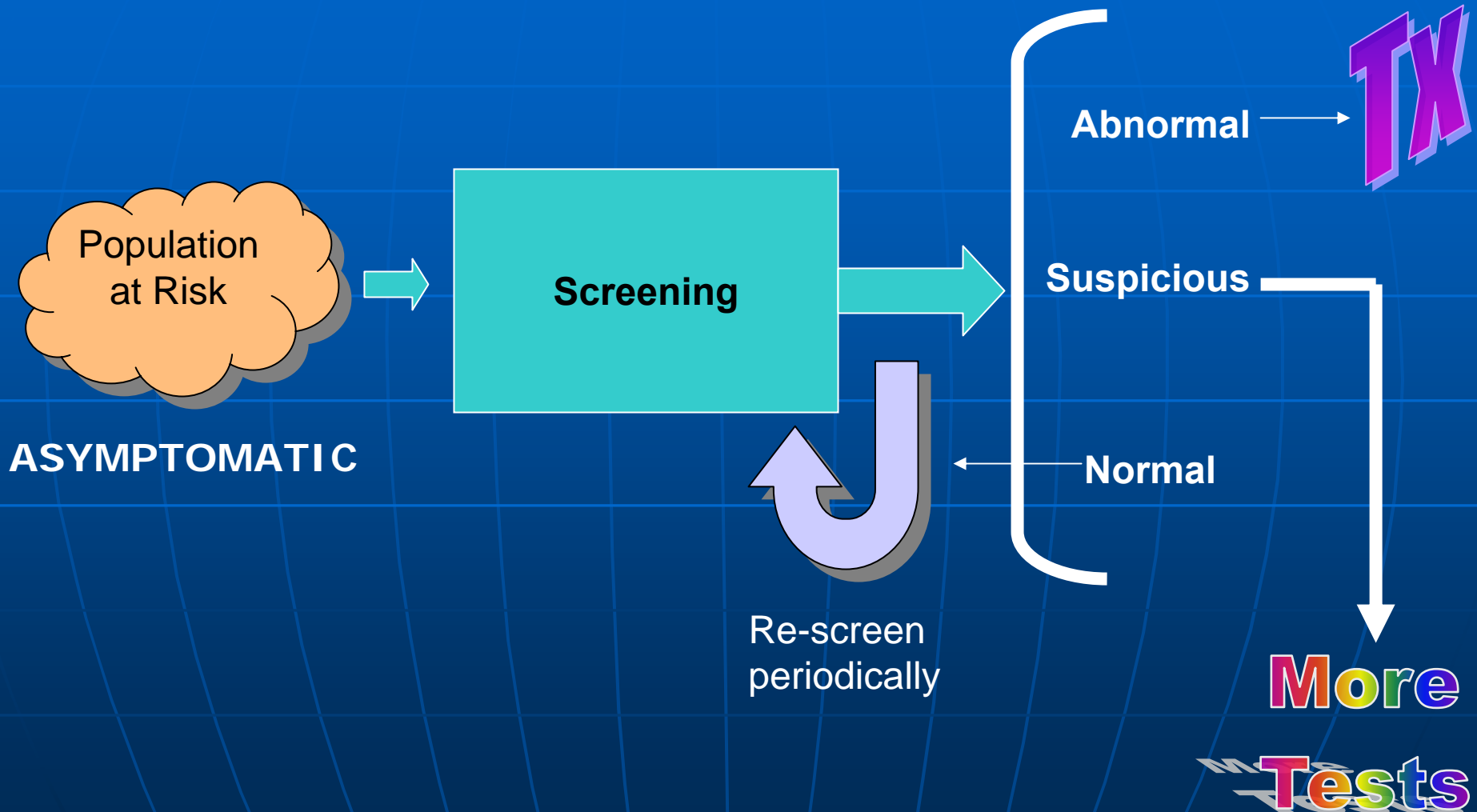

# Principle

- Screening will identify those at highest risk; and diagnostic test to separate individuals who require treatment from those who don't.
  - Accuracy of diagnostic test/ procedure must be higher than screening test
  - Gold standard is pathologic diagnosis (based on tissue sampling)

# Breast Biopsy



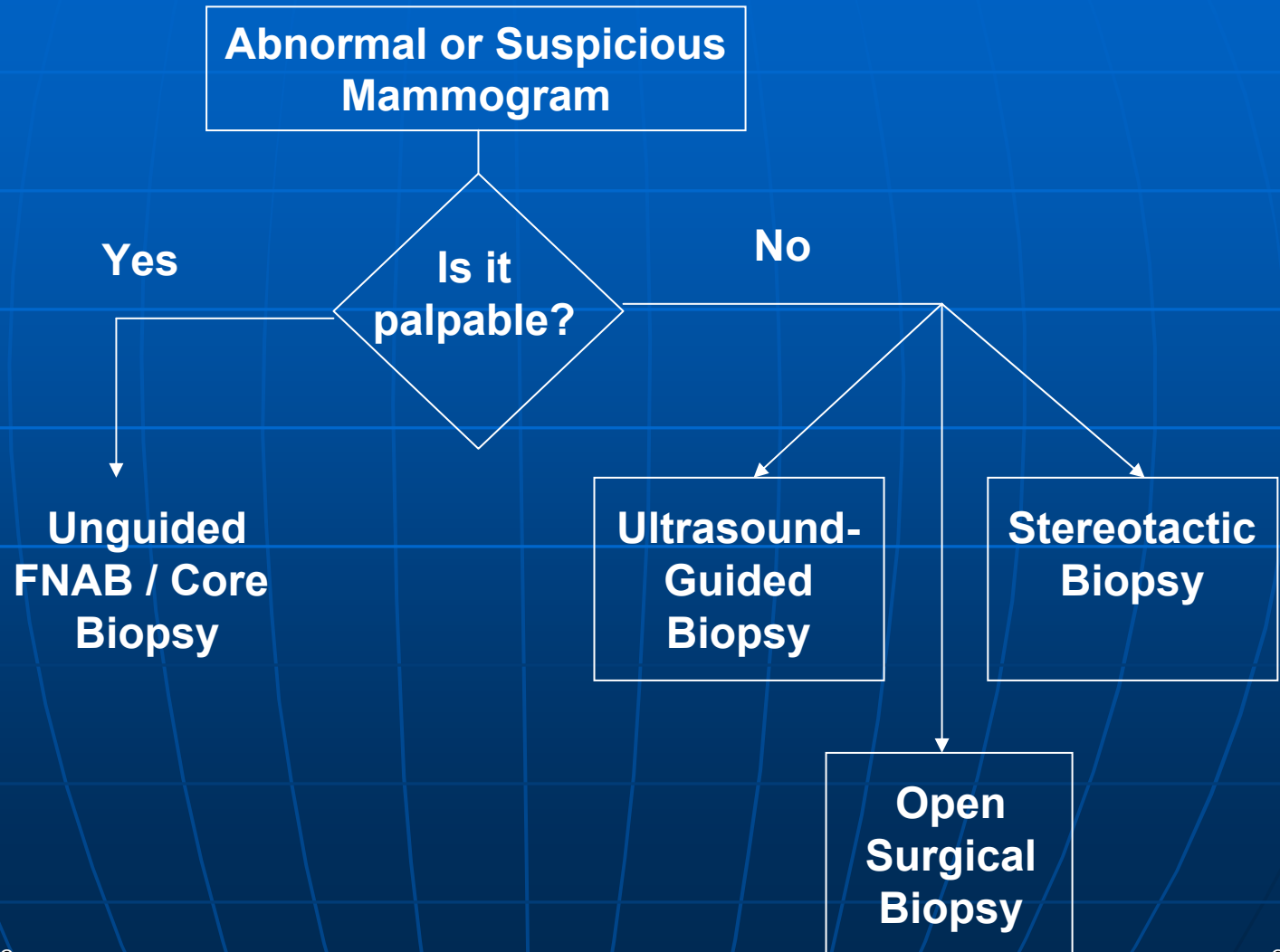

# CORE BIOPSY



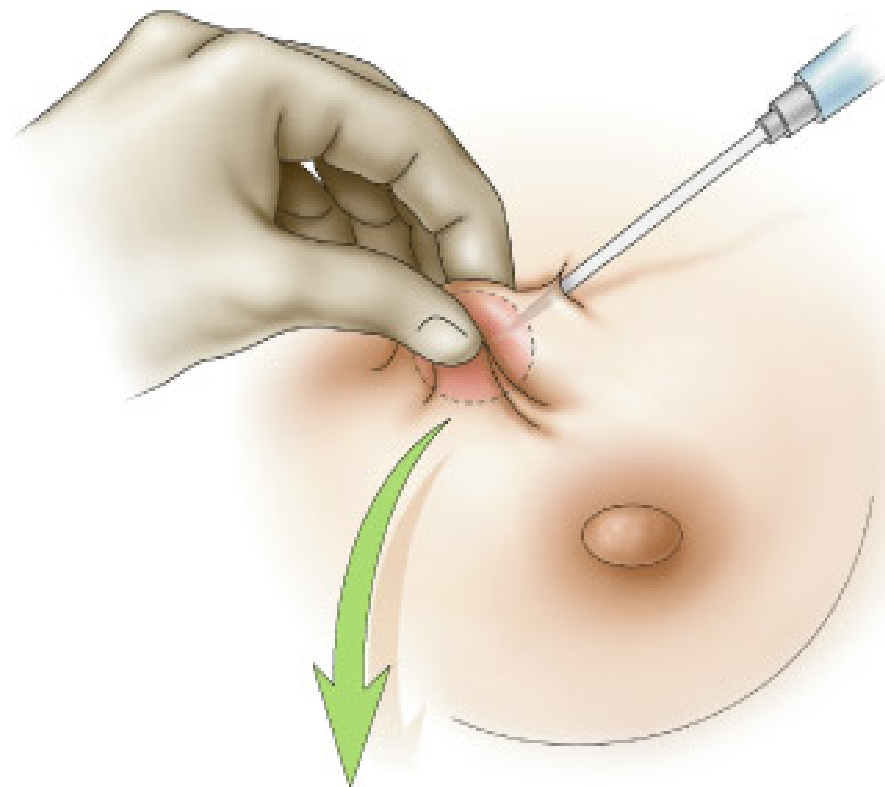

**A needle is placed within the dominant mass, the contents withdrawn, and examined under a microscope**



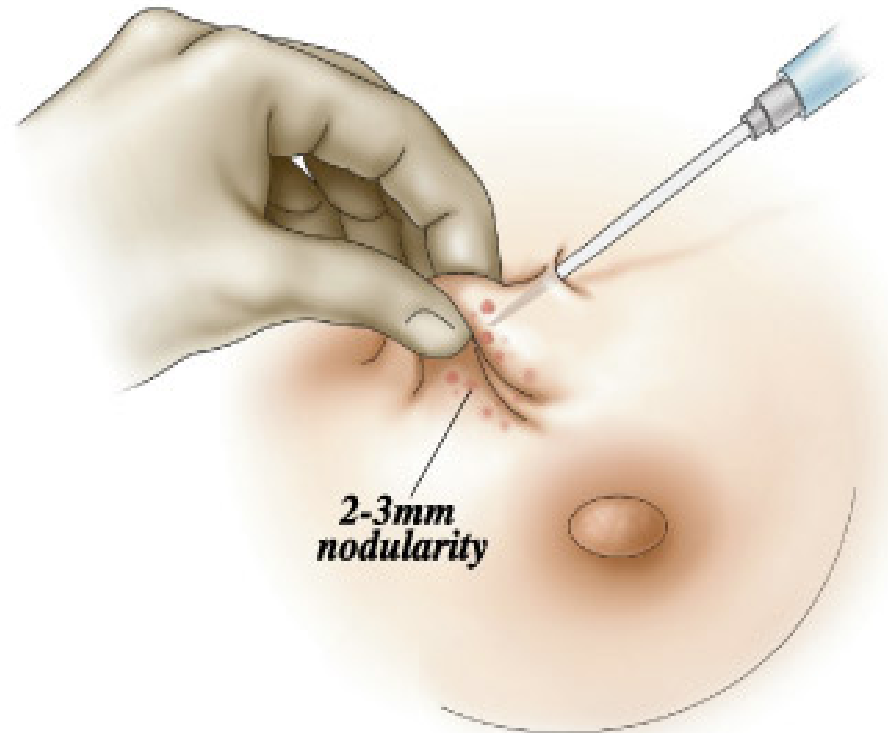

**The nodularities are too small and diffuse to sample with the needle**

# Vacuum assisted mammotomy

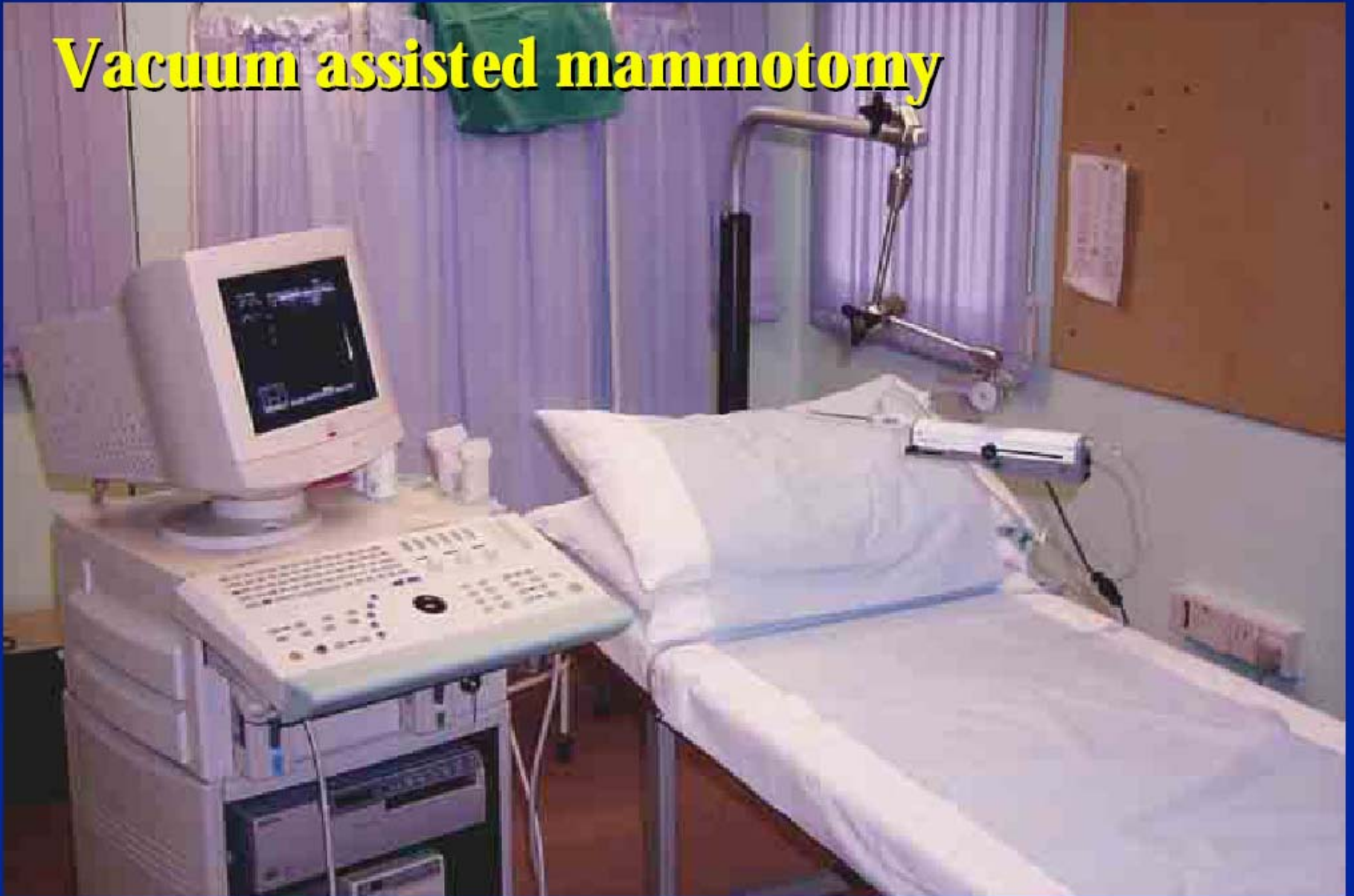

# Ultrasound-guided breast biopsy



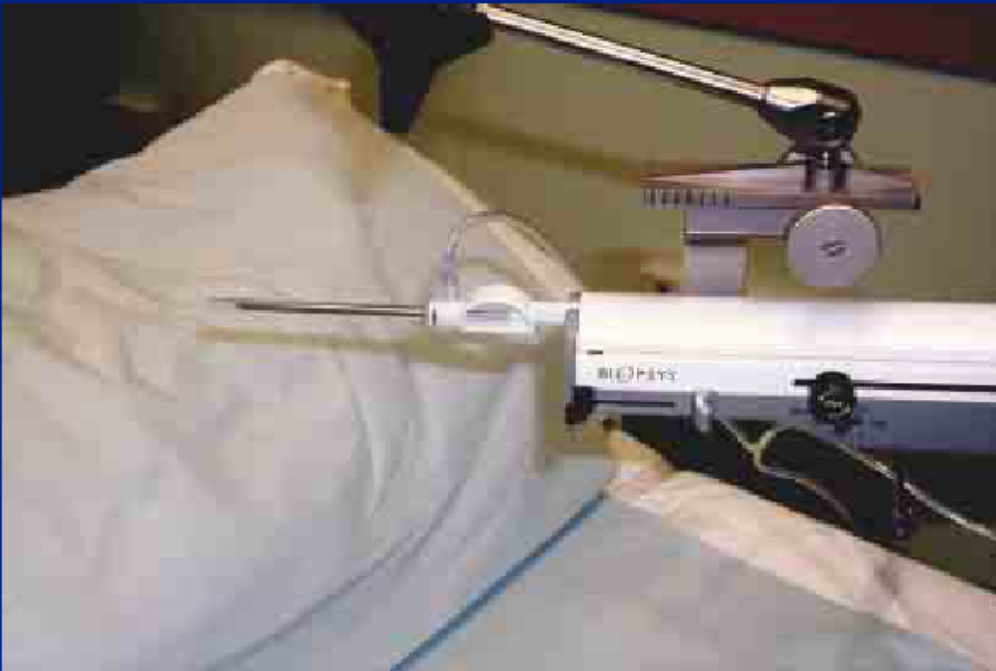

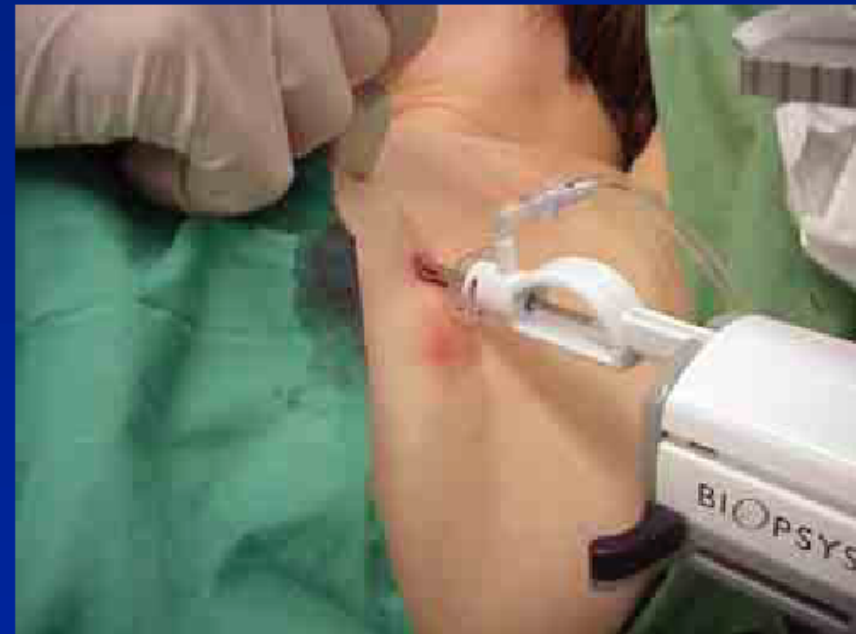

# STEREOTACTIC BIOPSY















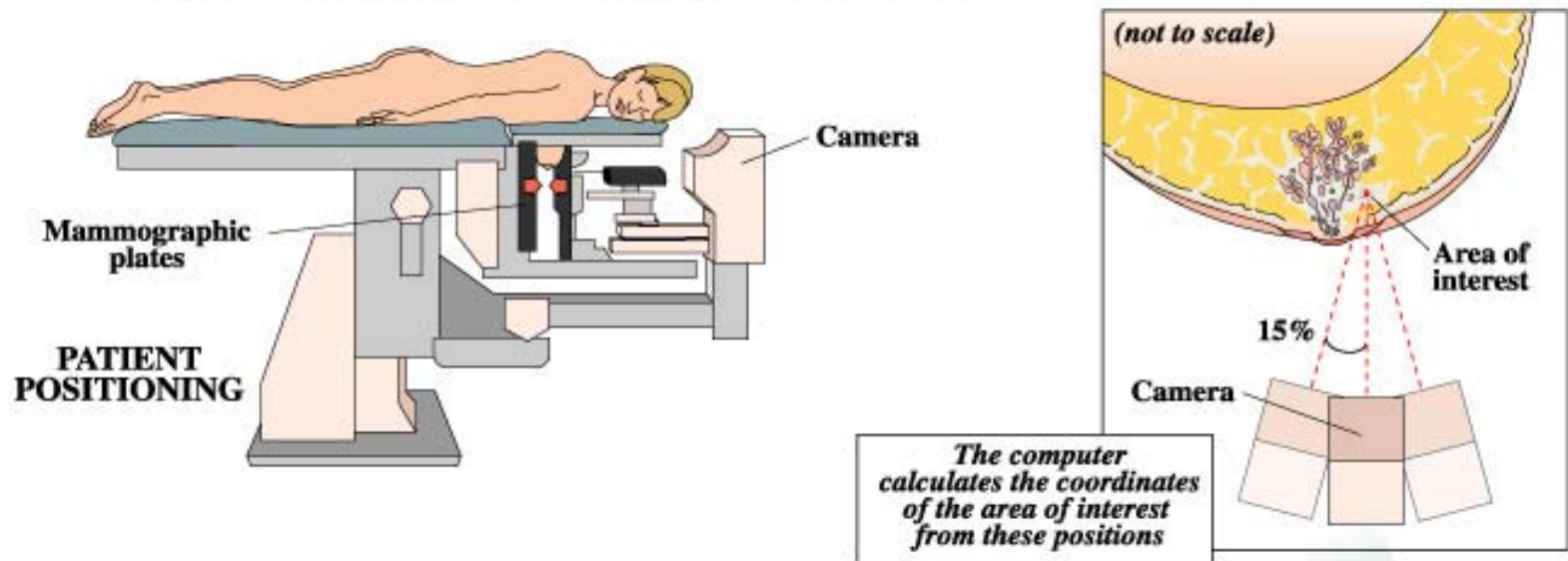

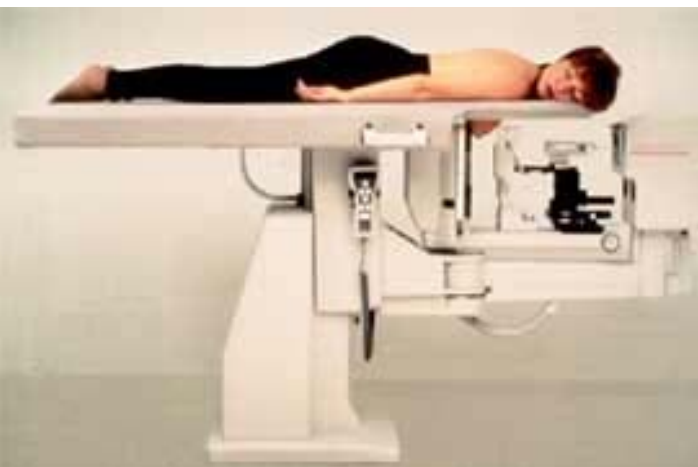

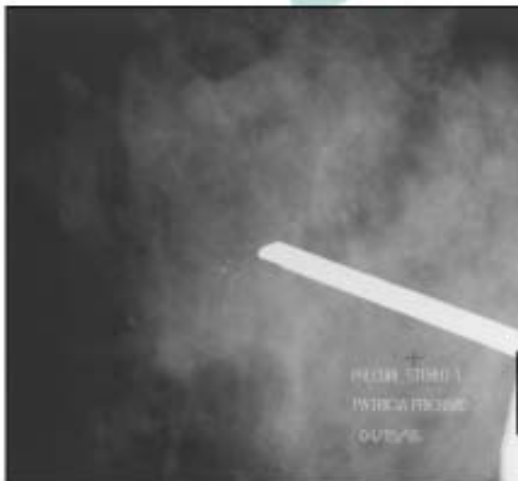

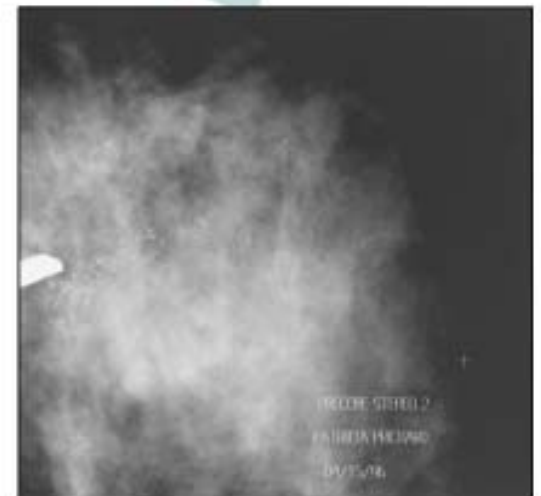

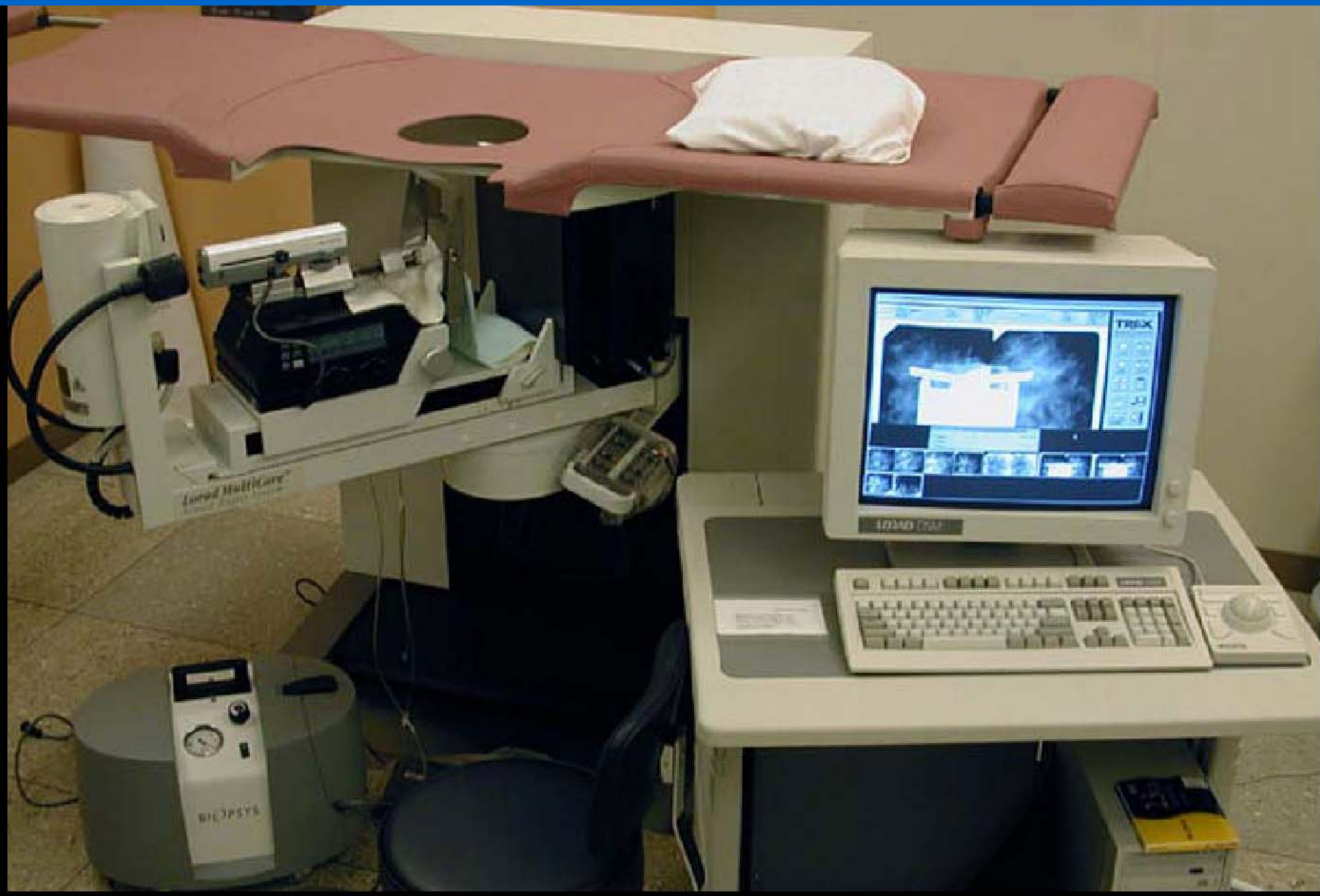

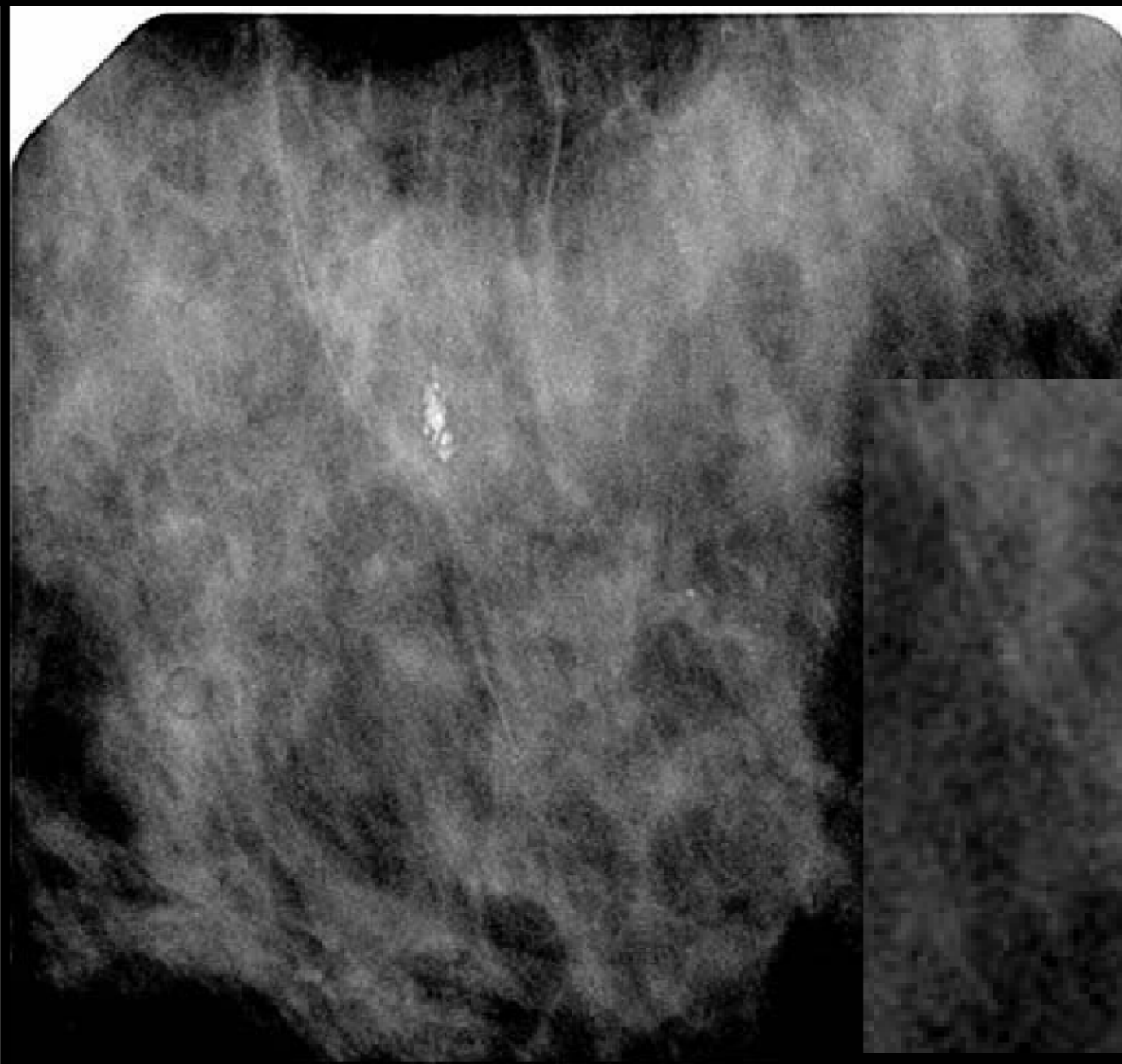

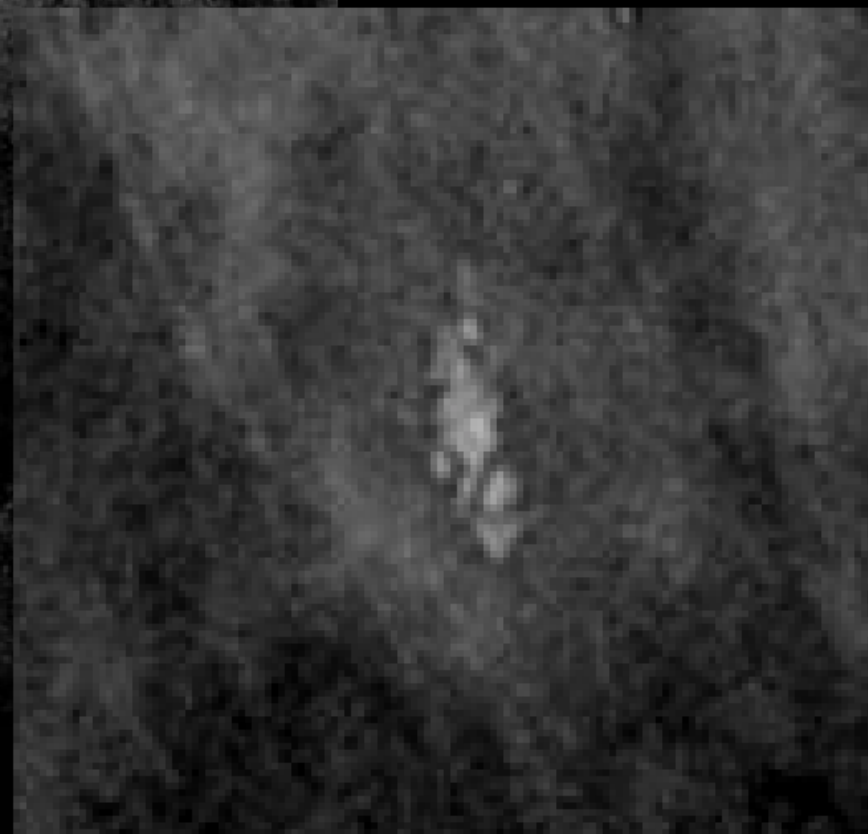

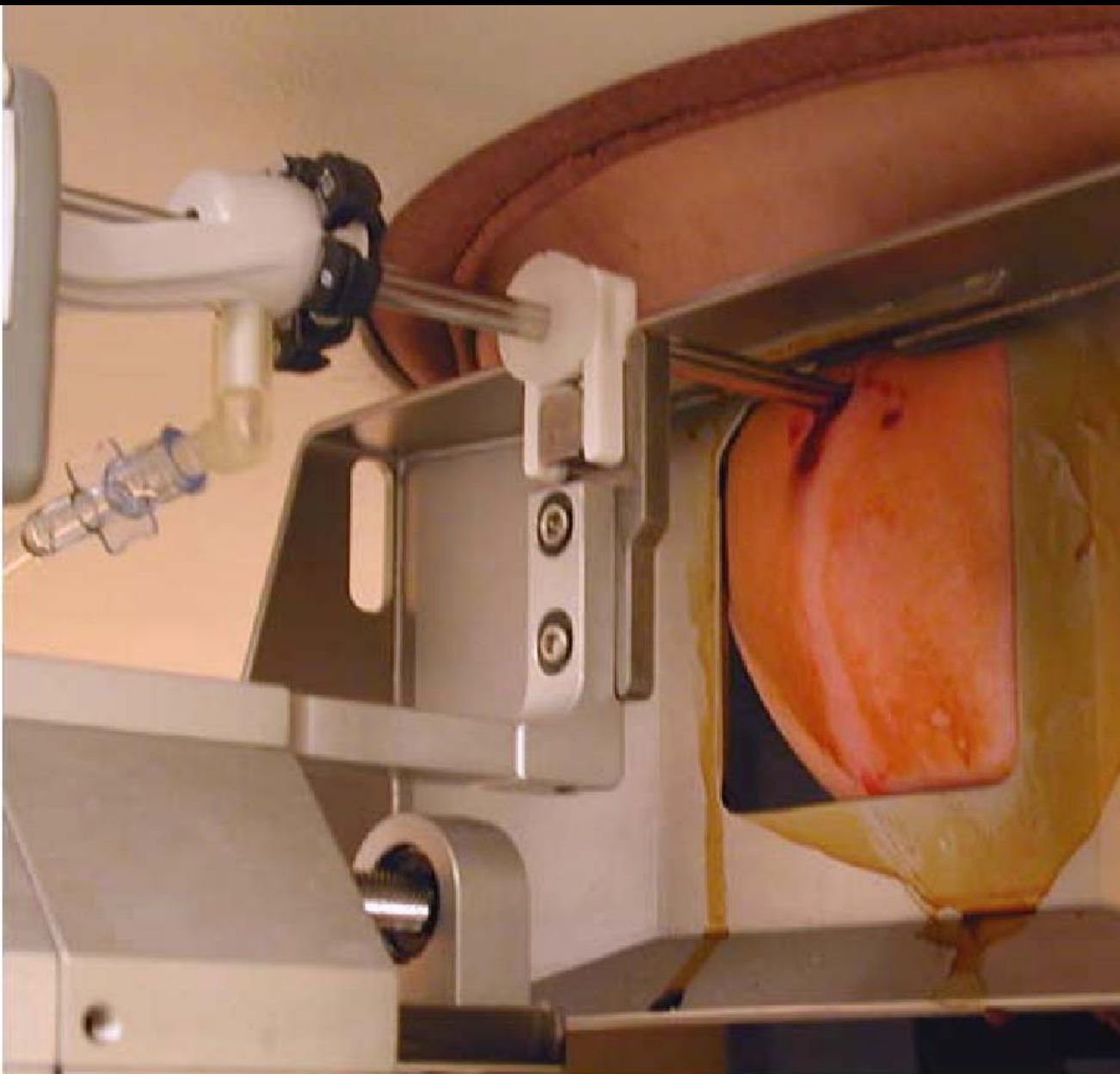

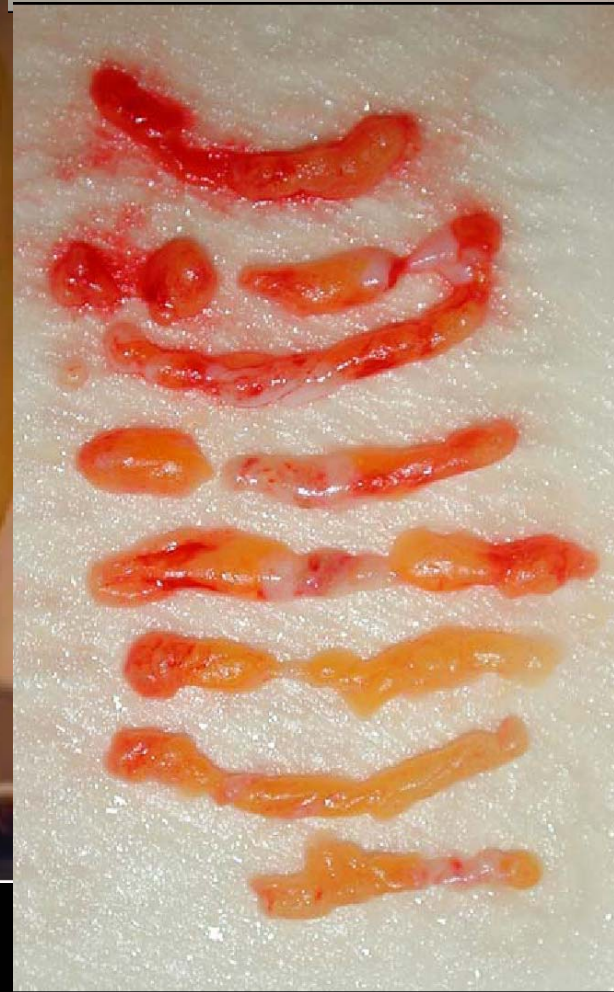

# It's all about Options

- There is no single “best” solution
- Individuals want different therapy options
- Choices depend on the confidence, skill and demeanor of the surgeon / radiologist and their working relationship
- In different settings, the same patient will be offered different alternatives

# Following up incidental findings may do more harm than good

- "A healthy 40-year-old", doctors sometimes joke, "is one who hasn't been worked up yet."
- Overdiagnosis
- Incidental findings = Incidentalomas
  - Benign lesions such as small liver cysts and granulomas that do not cause symptoms, or lead to morbidity or mortality.
  - Benign neoplasms, such as adrenal adenomas.
  - Anatomic abnormalities such as retroaortic renal veins.
  - Findings that show normal and age-appropriate degenerative changes, such as aortic atherosclerosis or spinal degeneration.
  - Findings related to old trauma or prior surgery.

# Bill Casarella, MD



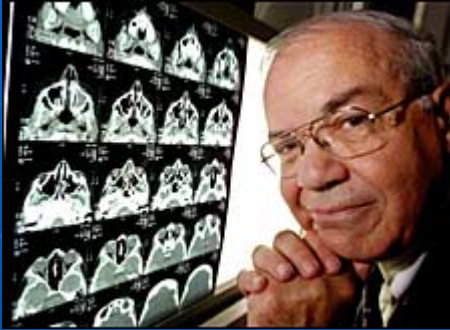

A doctor's story:  
Scans may not be worth it



Last December, Dr. William Casarella, 64, the head of radiology at Emory Healthcare, had a virtual colonoscopy, a new screening test for colon cancer. The test uses a CT scanner to check for polyps in the colon, but it also images other organs. Casarella's test found several abnormalities, which led to painful and expensive follow-up tests.

*"The virtual colonoscopy was relatively easy, and it didn't show any problems with my colon. But it found a small mass in my left kidney, a mass in my liver and seven or eight spots in my lung."*

12 September 2003



# Bill Casarella, MD



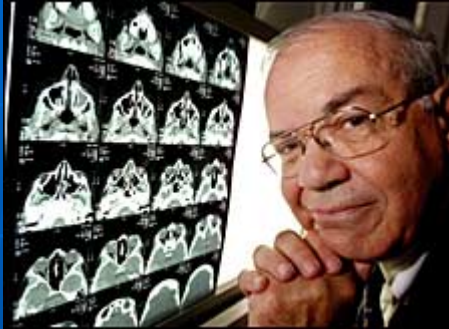

*"I was in the hospital for four days, with a chest tube, a bladder catheter, an epidural for pain control and a central IV for antibiotics. The incision went right through the chest wall, and it was extremely painful. It was hard to breathe and cough. It still feels numb. I was off work for 2 1/2 weeks, and it took four to six weeks before I felt normal. The bill for the surgery and the hospital stay was \$47,000."*

12 September 2002





**NIH  
Consensus Development  
Program**



**NIH STATE-OF-THE-SCIENCE CONFERENCE STATEMENT**

# **Management of the Clinically Inapparent Adrenal Mass (Incidentaloma)**

**Final Statement  
July 16, 2002**



**State-of-the-Science Statement**

*(formerly known as "Technology Assessment Statements")*

**NIH Consensus Development Program**

# Incidental adrenal mass

- Common with contrast-enhanced CT
  - approximately 2% of contrast-enhanced CT examinations
- The majority of these are usually benign, even in oncologic patients with lung cancer.
- Incidental adrenal masses are a leading cause of radiology self-referral from abdominal CT examinations

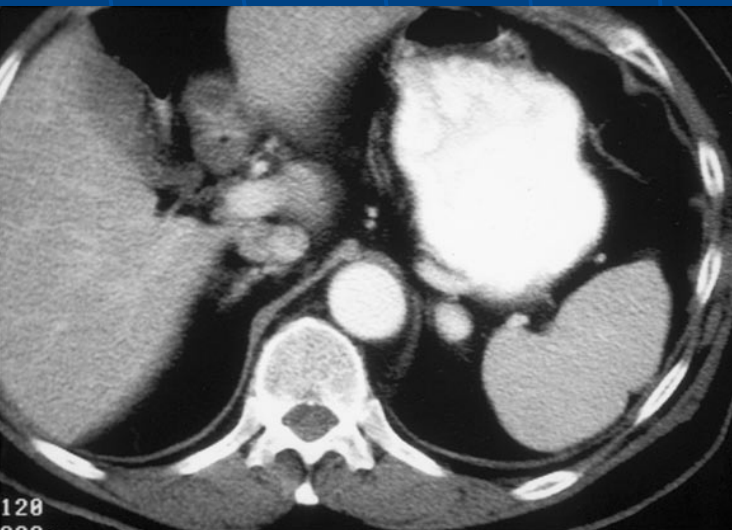

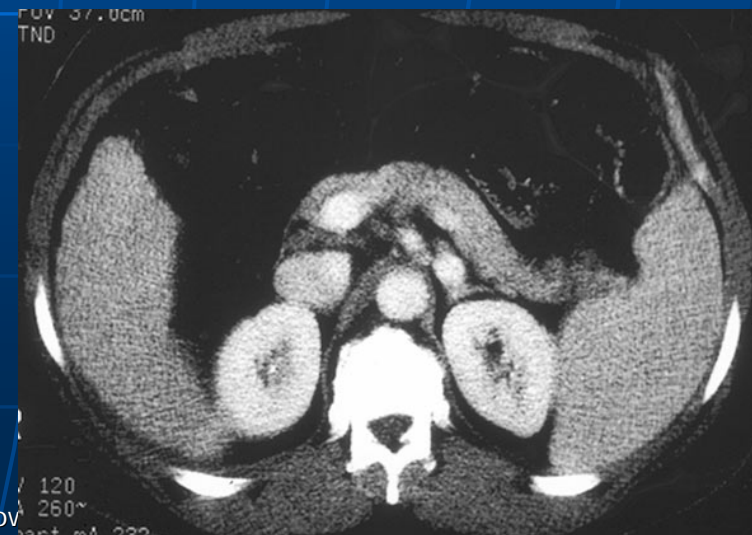

# Adrenal Incidentaloma

**Normal**



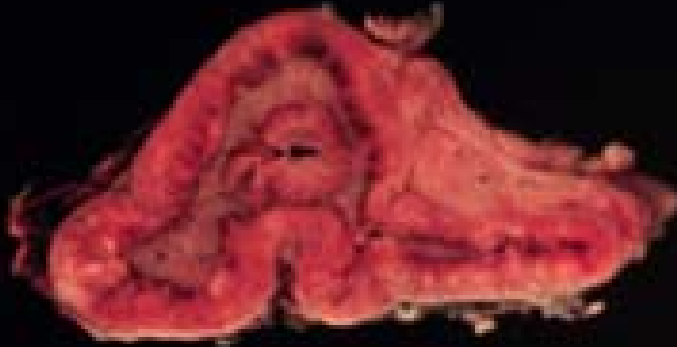

**Benign  
Adenoma**



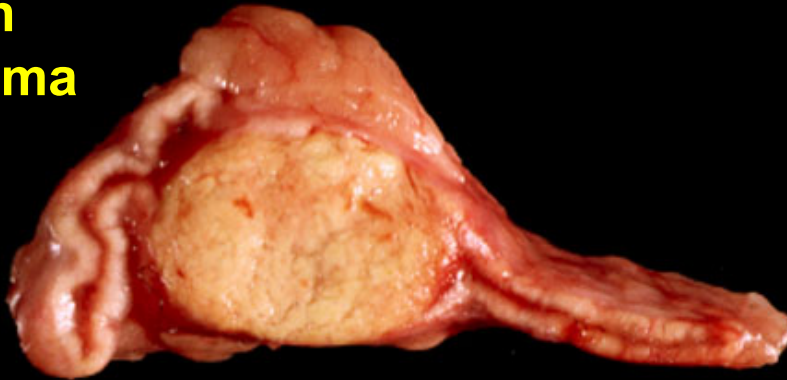

Note the distorted shape of the adrenal gland.



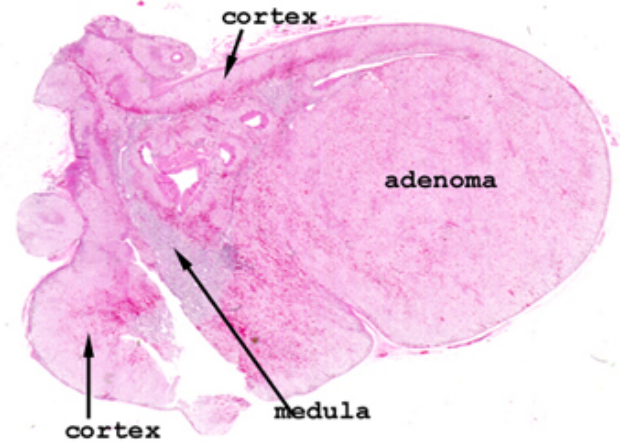

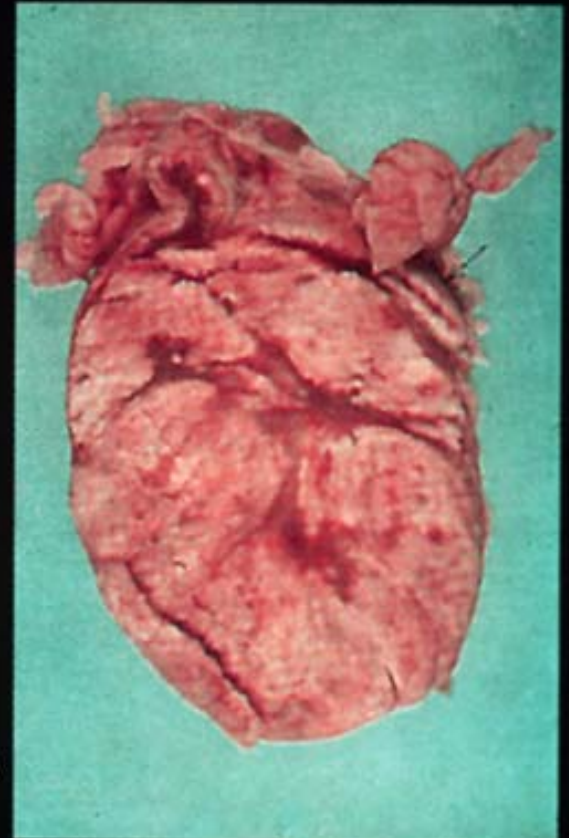

# Conclusions

- The management of **clinically inapparent adrenal masses** is complicated by limited studies of incidence, prevalence, and natural history, including the psychologic impact on the patient who is informed of the diagnosis.
- ...**the prevalence of clinically inapparent adrenal masses will continue to escalate.**
- The low prevalence of adrenal cortical carcinomas and the relatively low incidence of progression to hyperfunction **call into question the advisability of the current practice** of intense, long-term clinical followup of this common condition.
- **All patients with an incidentaloma** should have a 1-mg dexamethasone suppression test and a measurement of plasma-free metanephrines.

# Need for controlled studies

- The literature on adrenal incidentaloma has proliferated in the last several years.
- Unfortunately, the lack of controlled studies makes formulating diagnostic and treatment strategies difficult.
- The paucity of evidence-based data highlights the need for well-designed prospective studies.

# Surgical options

- **Either open or laparoscopic** adrenalectomy is an acceptable procedure for resection of an adrenal mass. The choice of procedure will depend upon the likelihood of an invasive adrenal cortical carcinoma, technical issues, and the experience of the surgical team.



# IGI Clinical Trials

- Most are single institution, one-armed, small n, early phase feasibility and safety

## SPECIAL COMMUNICATION

JAMA, July 17, 2002—Vol 288, No. 3, 358-362.

## The Continuing Unethical Conduct of Underpowered Clinical Trials

Scott D. Halpern, MSCE

Jason H. T. Karlawish, MD

Jesse A. Berlin, ScD

**M**ORE THAN 20 YEARS HAVE passed since investigators first described the ethical problems of conducting randomized controlled trials (RCTs) with insufficient power.<sup>1,2</sup> Because such studies cannot adequately test the hypotheses, they have been described as “scientifically useless”<sup>2</sup> and “ethically indefensible”<sup>3</sup> in their exposure of participants to the risks and burdens of human research.<sup>2,4</sup> Despite this long-standing

Despite long-standing critiques of the conduct of underpowered clinical trials, the practice not only remains widespread, but also has garnered increasing support. Patients and healthy volunteers continue to participate in research that may be of limited clinical value, and authors recently have offered 2 related arguments to support the validity and value of underpowered clinical trials: that meta-analysis may “save” small studies by providing a means

**Despite long-standing critiques of the conduct of underpowered clinical trials, the practice not only remains widespread, but also has garnered increasing support....**

potential participants in underpowered trials so they may make autonomous enrollment decisions, and the circumstances in which the prospects

# Institute of Medicine Report on Small Clinical Trials (2001)



## **Small Clinical Trials: Issues and Challenges**

Committee on Strategies for Small-Number-Participant Clinical Research Trials, Board on Health Sciences Policy

222 pages, 6 x 9, 2001.

# ACRIN trials of IGI

- [www.acrin.org](http://www.acrin.org) = NCI Cooperative Group
- **Phase I/II Study of Percutaneous Radiofrequency Ablation of Bone Metastases Using CT Guidance (ACRIN Protocol A6661 - Open)**
- **Percutaneous Radiofrequency Thermal Ablation of Hepatocellular Carcinoma: A Multi-Center Phase II Trial to Determine the Success Rate of Local Tumor Eradication (ACRIN Protocol A6663 - In Development)**
- **Randomized Phase I/III Study of Systemic Chemotherapy With or Without Hepatic Chemoembolization for Liver-Dominant Metastatic Adenocarcinoma of the Colon and Rectum (ACRIN Protocol A6655 - Open)**

# Summary of Requirements

- Post-screening: Reduce biopsy FN & TN (where FP is unlikely since histopathology is “gold standard”)
- Integrate screening / diagnosis in same system = “real time”
- More options to current procedures with MIS approach
- Incorporate eClinical Trial tools in systems as a design requirement

# Conclusion

- IGI provides needed options to current modes of therapy
- Post-screening diagnosis and therapy are important potential areas for IGI
- Incidental findings produce dilemma – need immediate characterization
- Evidence for IGI benefit requires better methodology for in vivo testing of emerging technologies on humans